Liver Cystic lesions

Well defined solitary cyst

(Well defined, echo free , usually less than 3cm)

Ex. Simple hepatic cyst, small hydatid cyst



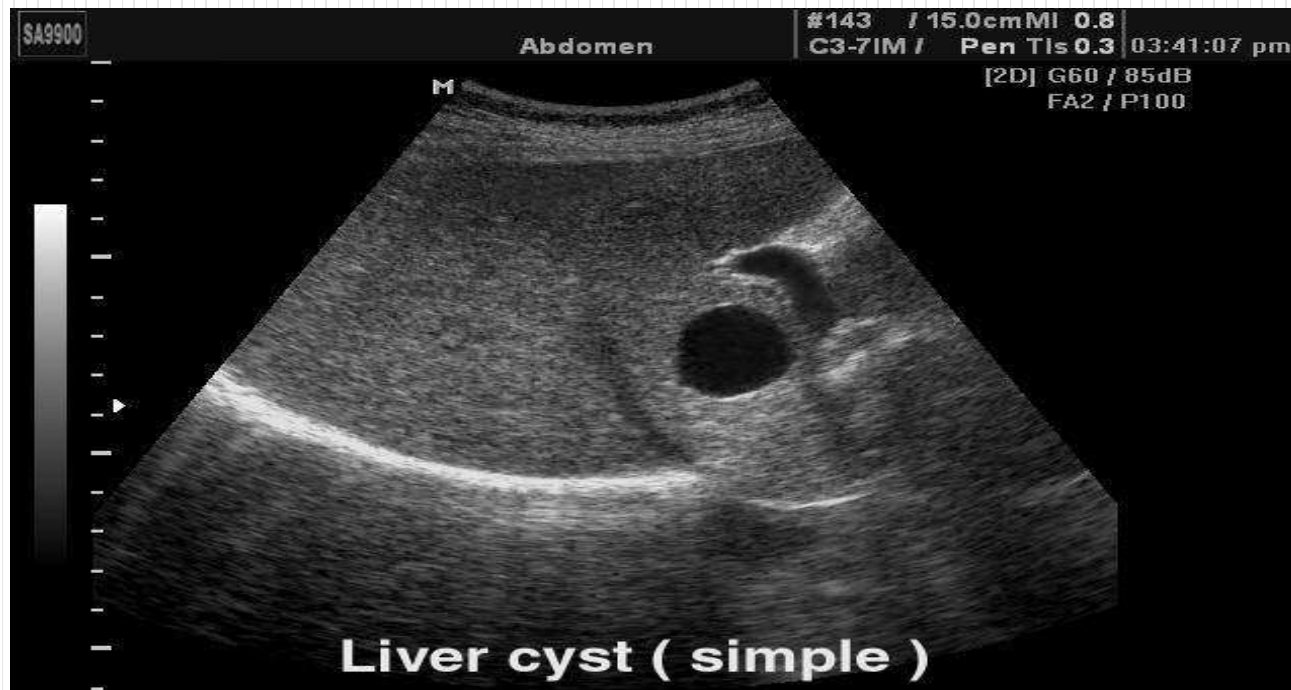

Liver Cystic lesions

solitary cyst with thick irregular outline

Ex. Liver abscess



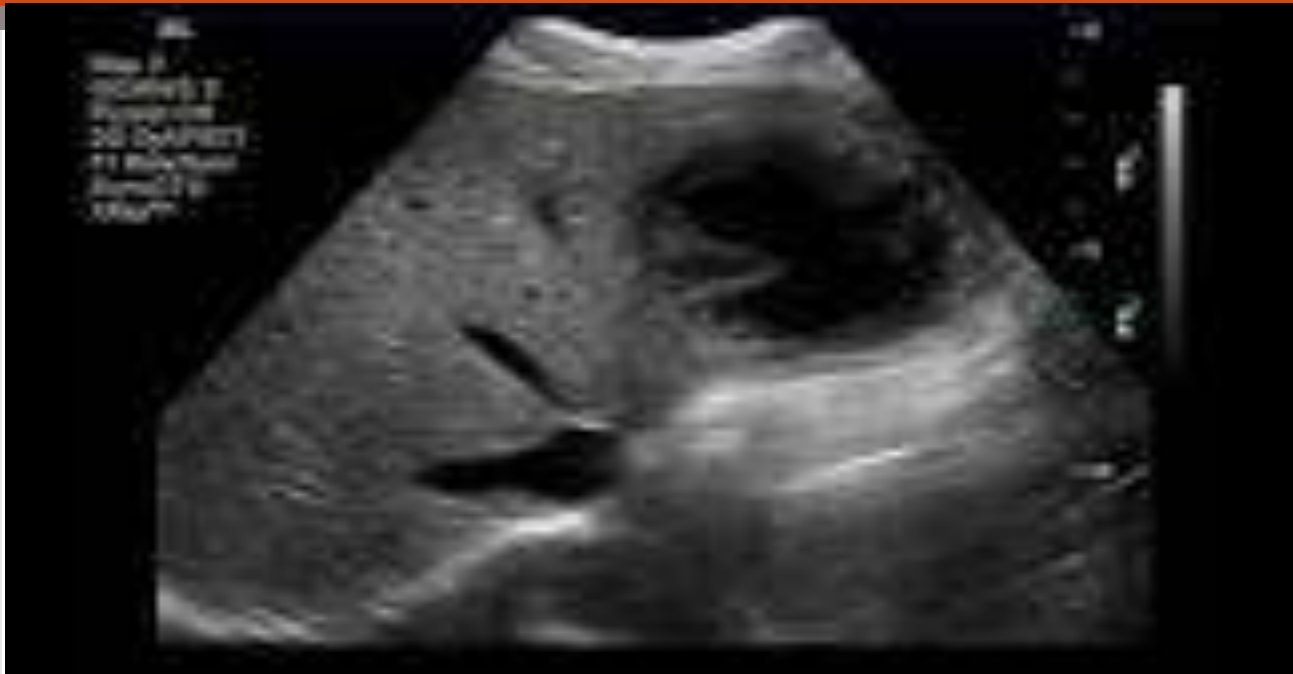

Liver Cystic lesions

Multiple cystic lesions

Ex. Polycystic liver



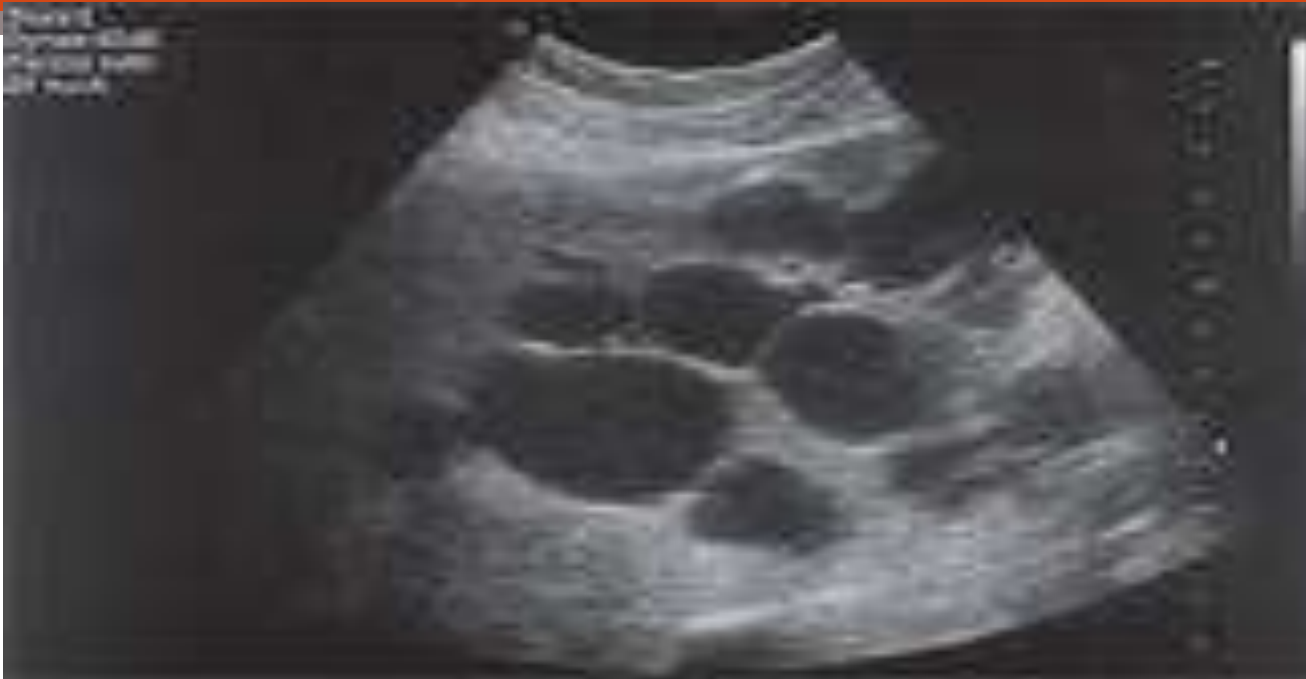

Liver Cystic lesions

Complex liver cyst

Ex. Hemorrhagic liver cyst



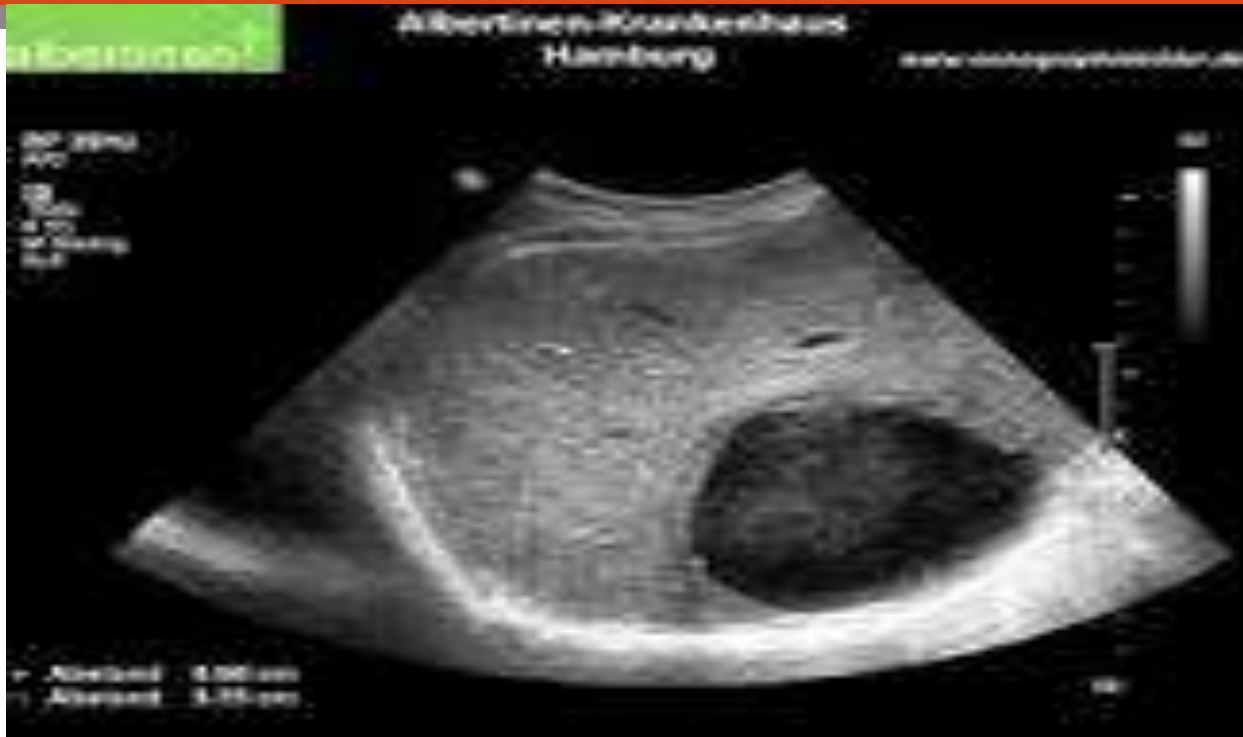

Liver Cystic lesions

Ruptured hydatid liver cyst

Double linear echo wall



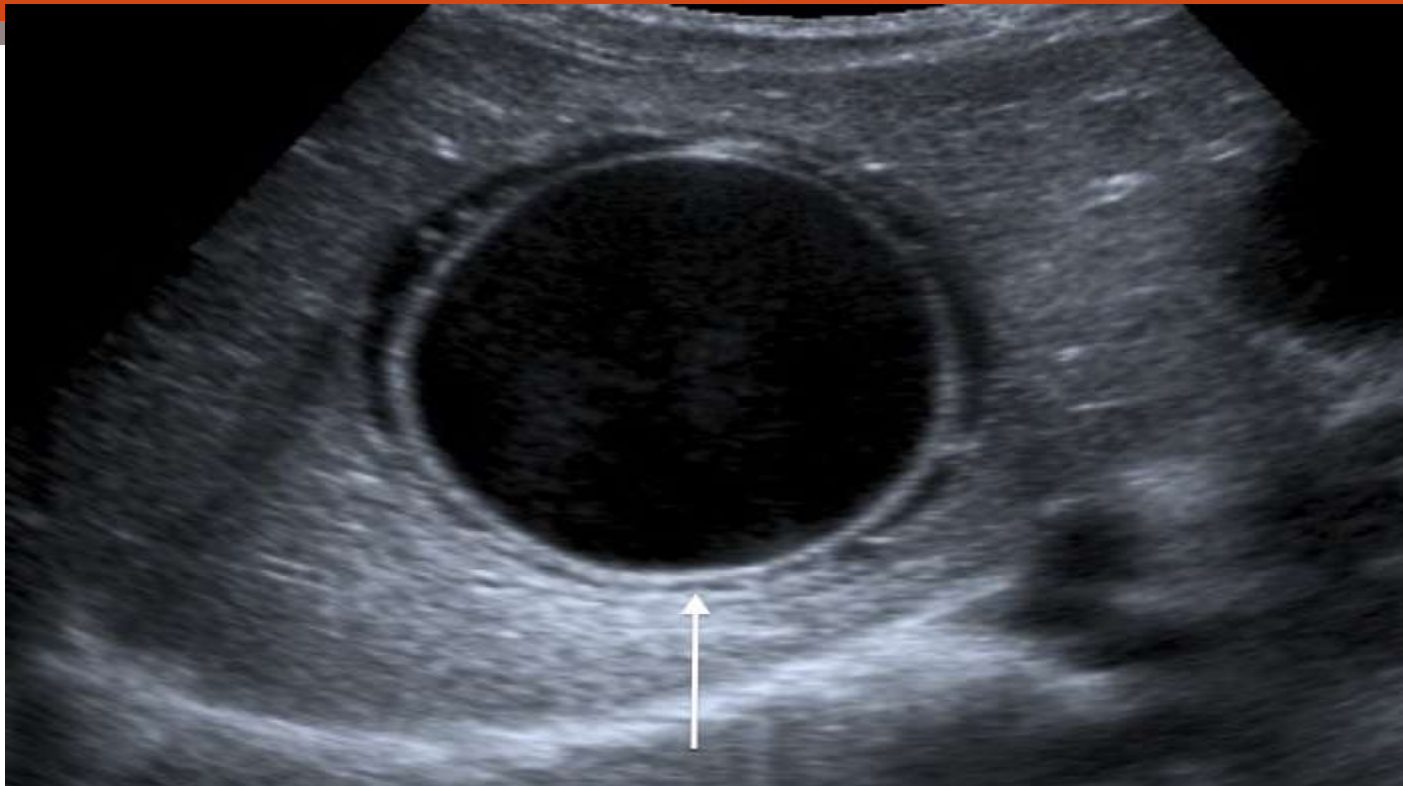

Liver Cystic lesions

Multi vesicular hydatid liver cyst

Contain multiple vesicles



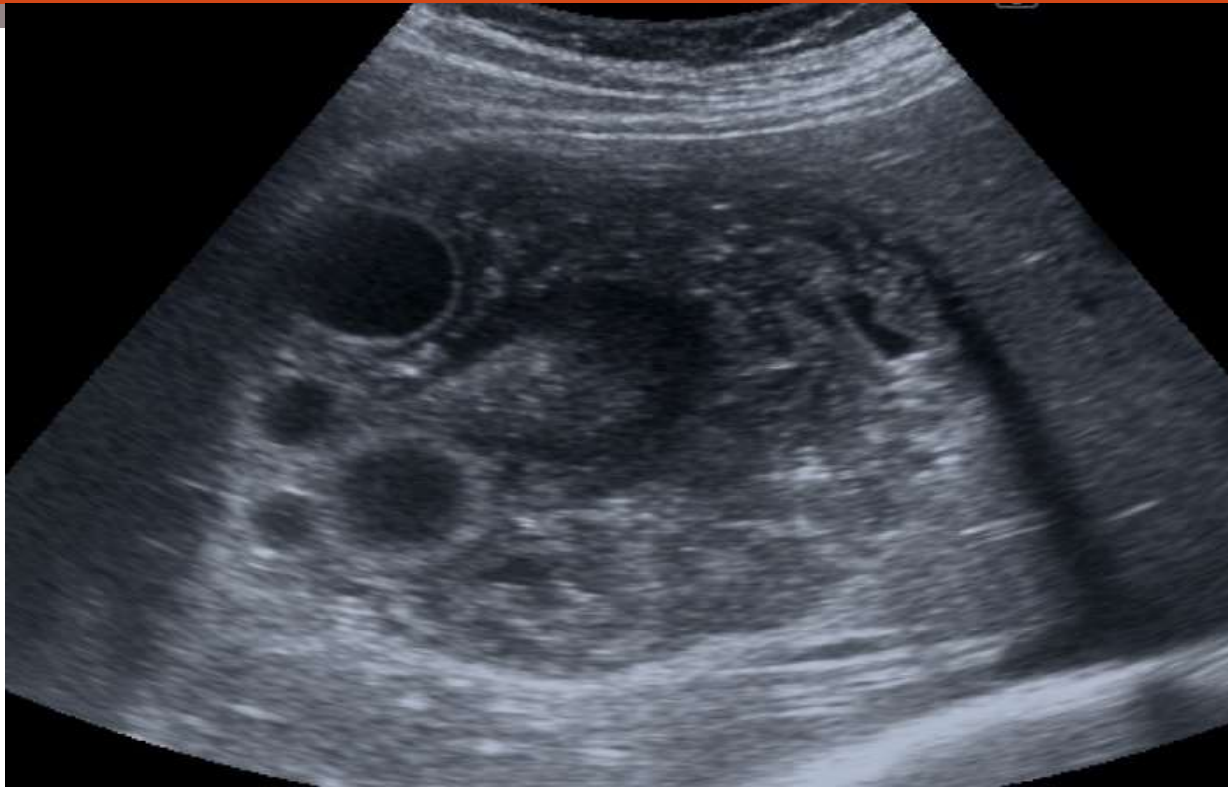

Liver Cystic lesions

Calcified hydatid liver cyst



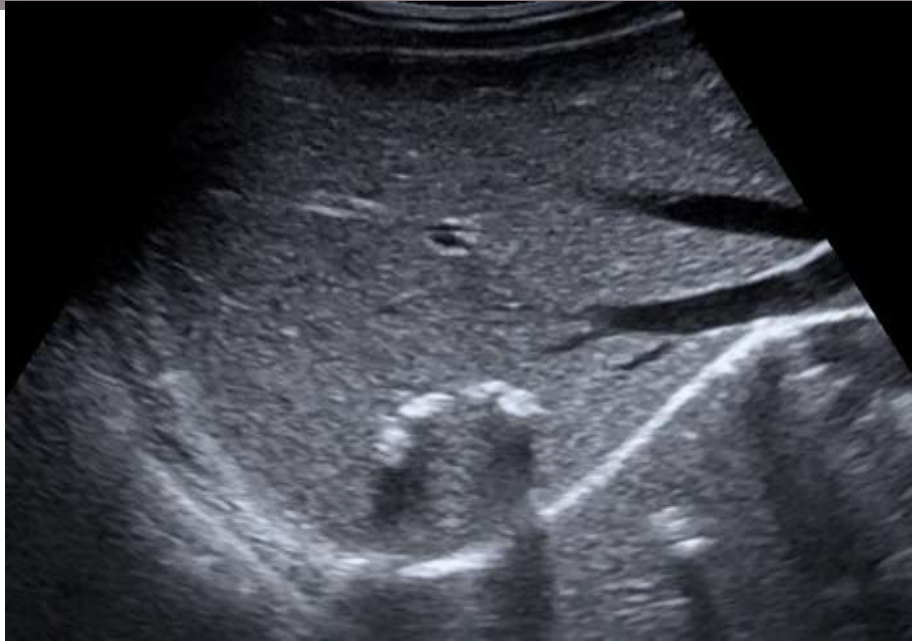

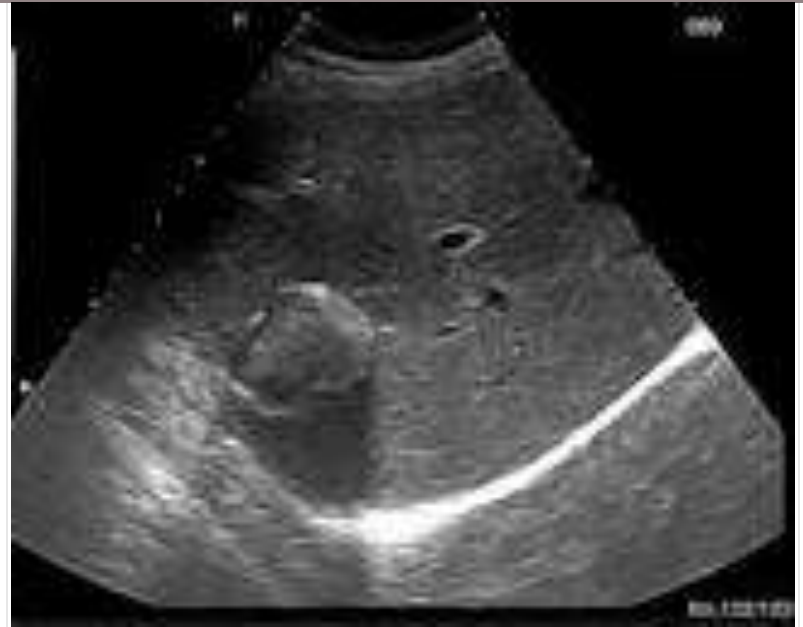

Thank you