SKELETON OF THE CHEST









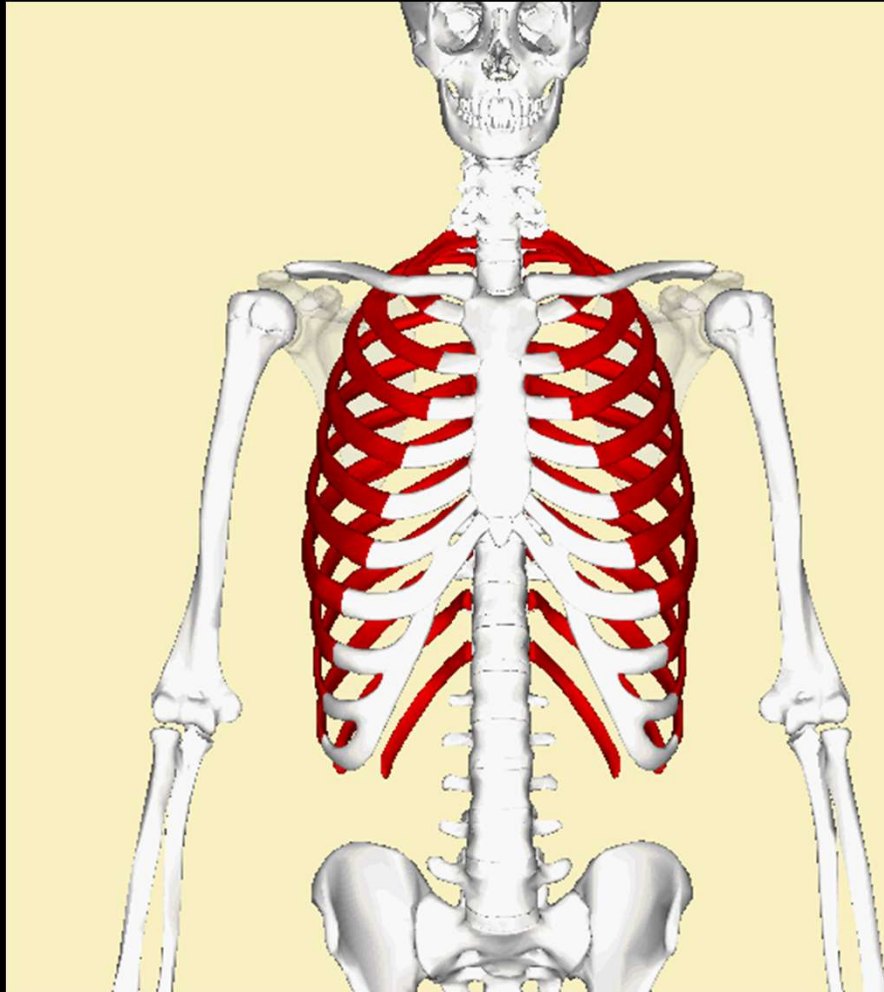

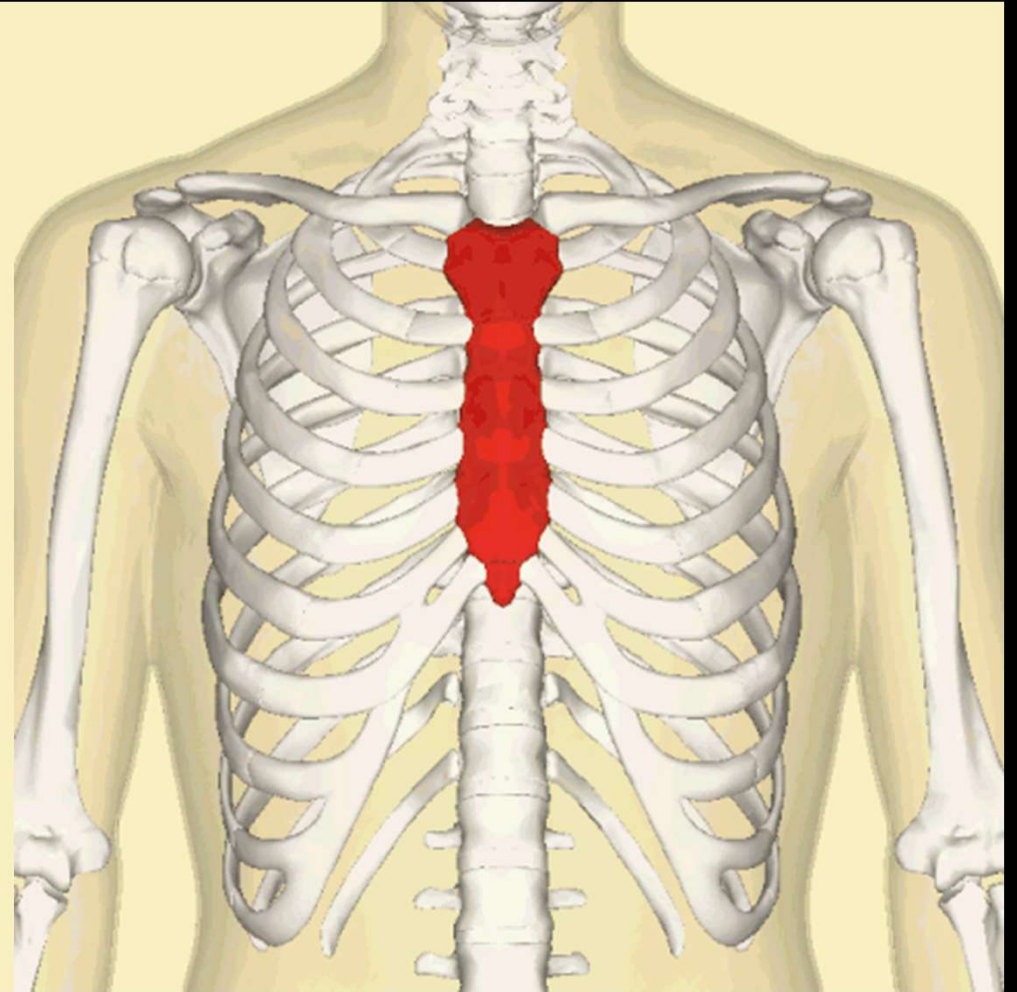

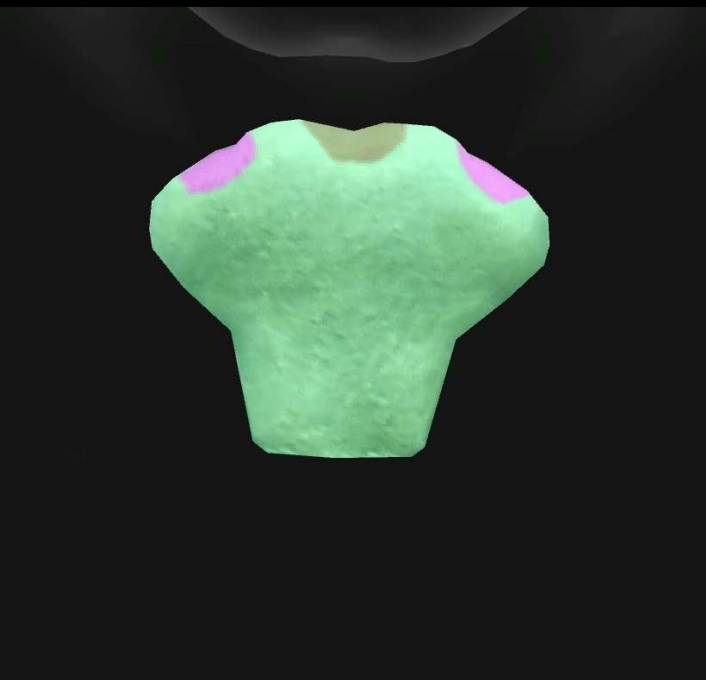

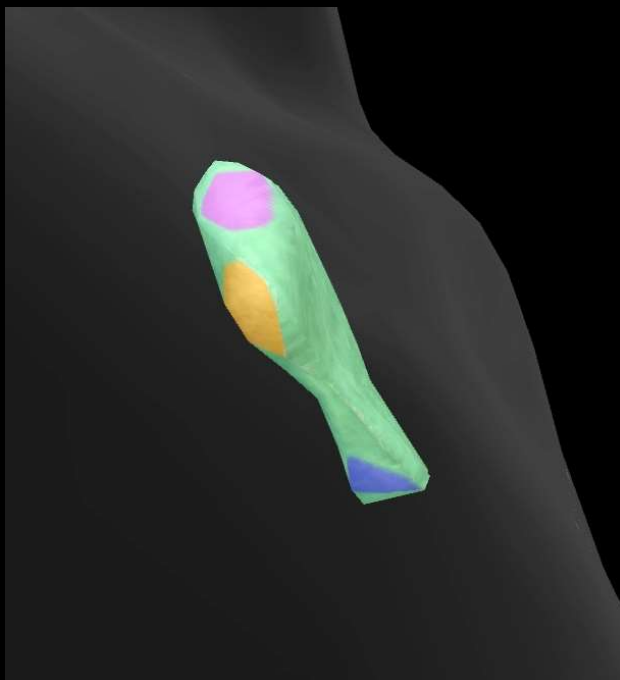

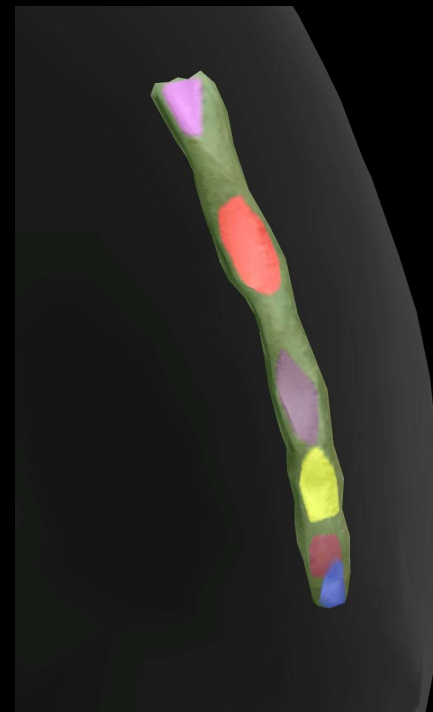

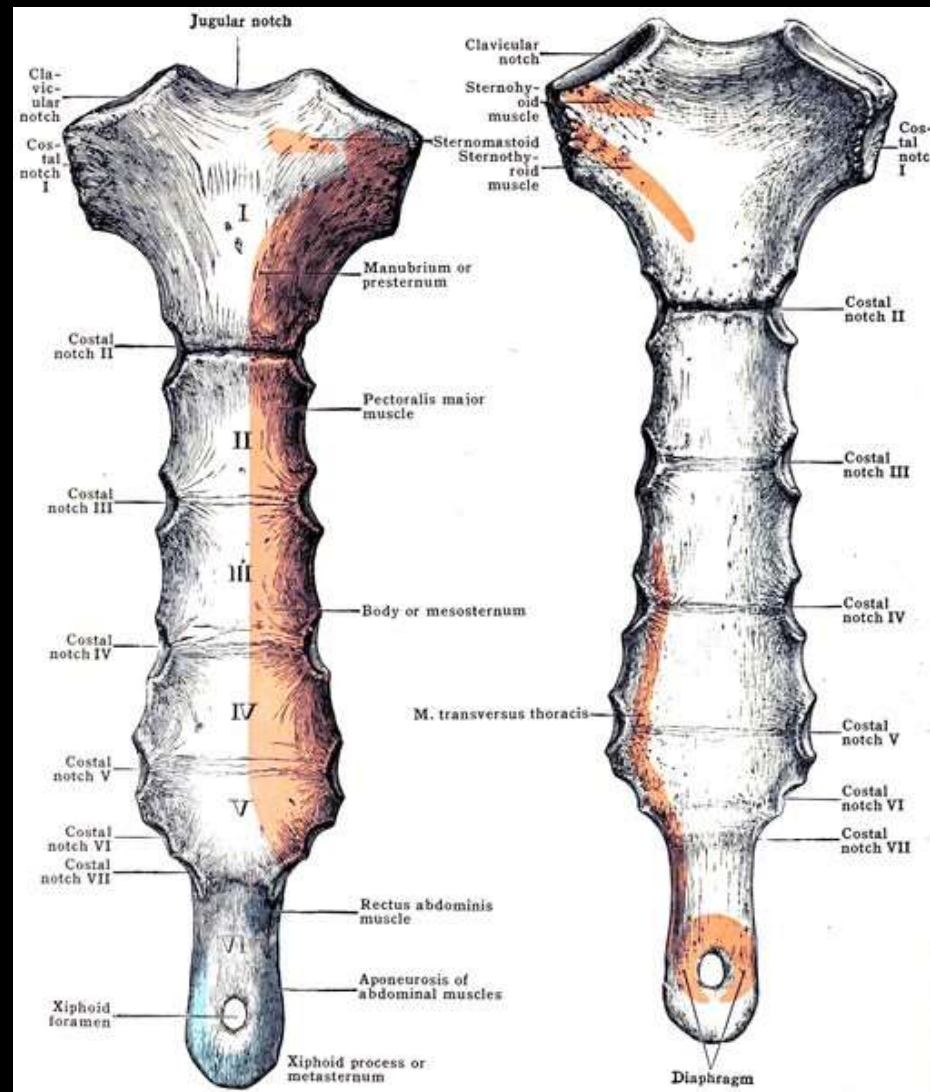

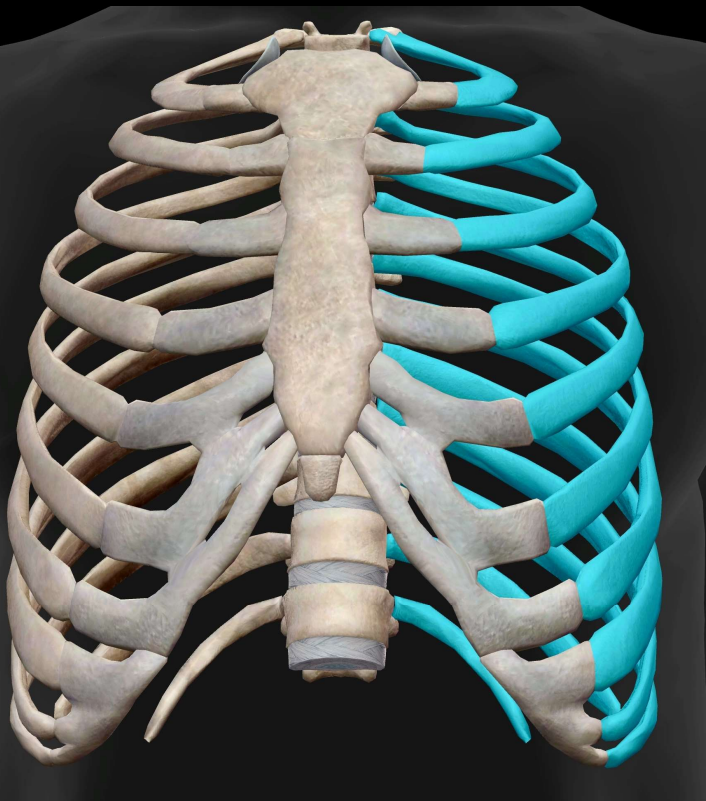

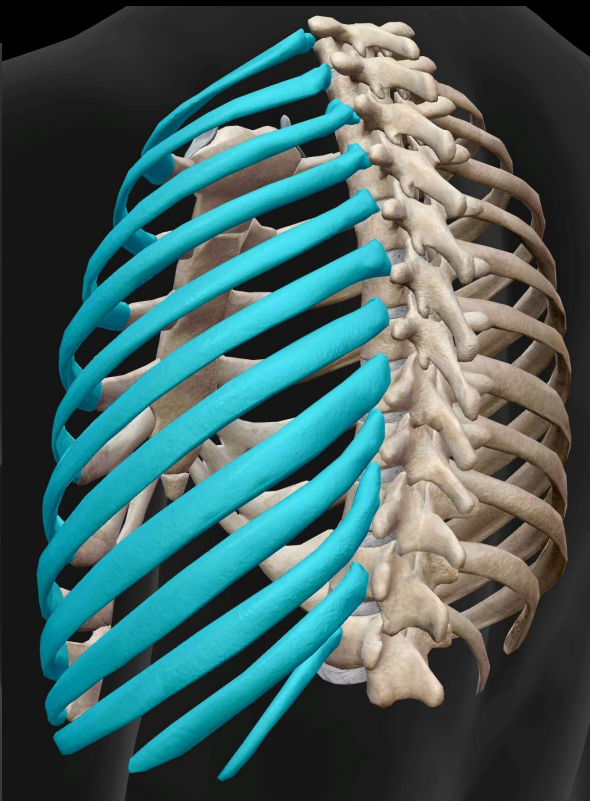

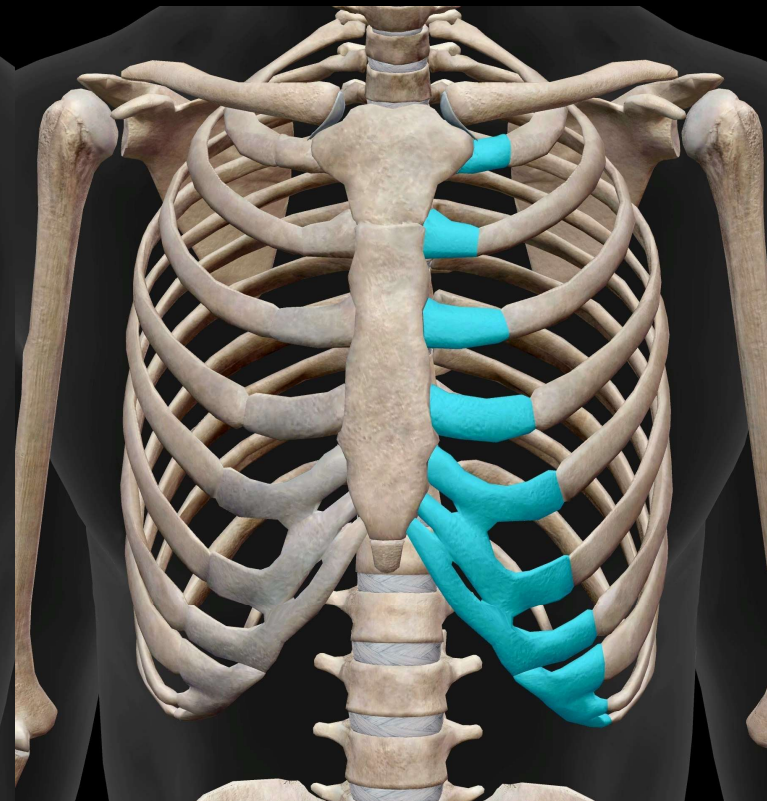

Typical ribs (3-9)



Anterolateral view

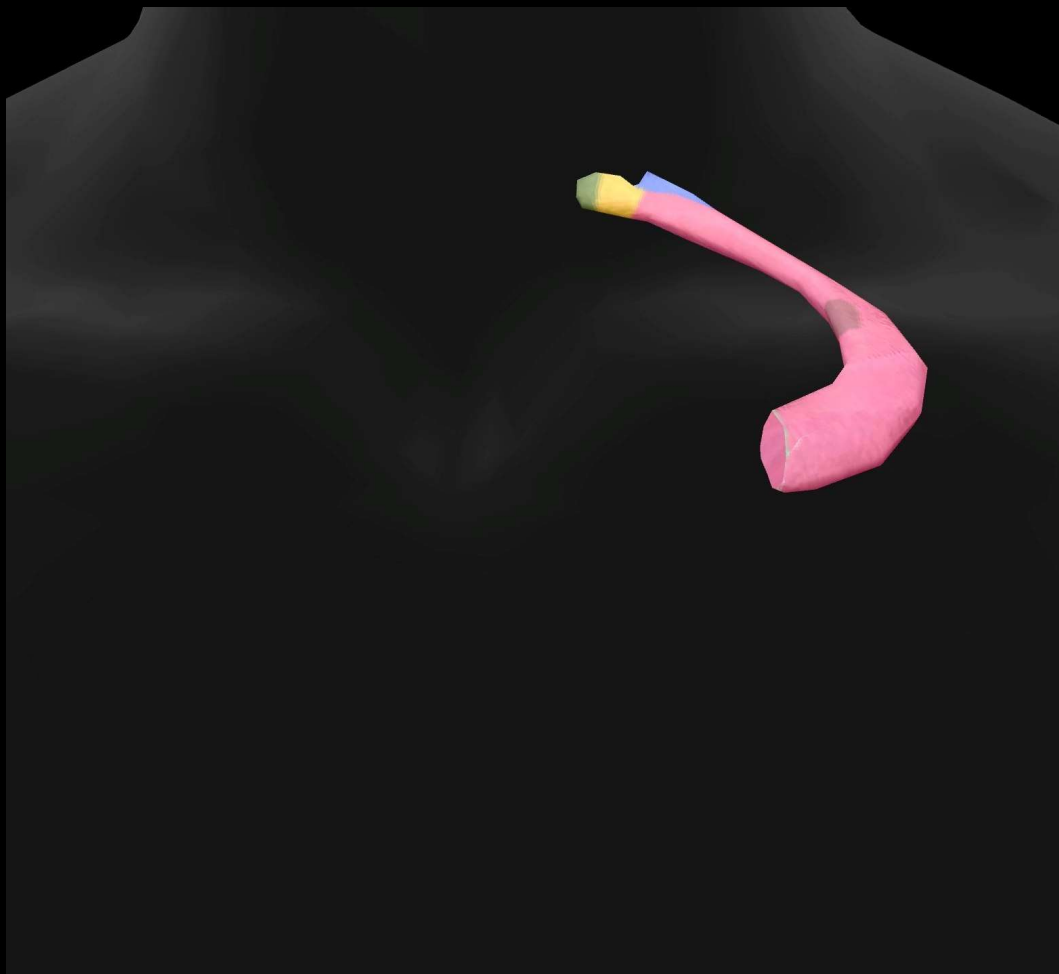

First rib



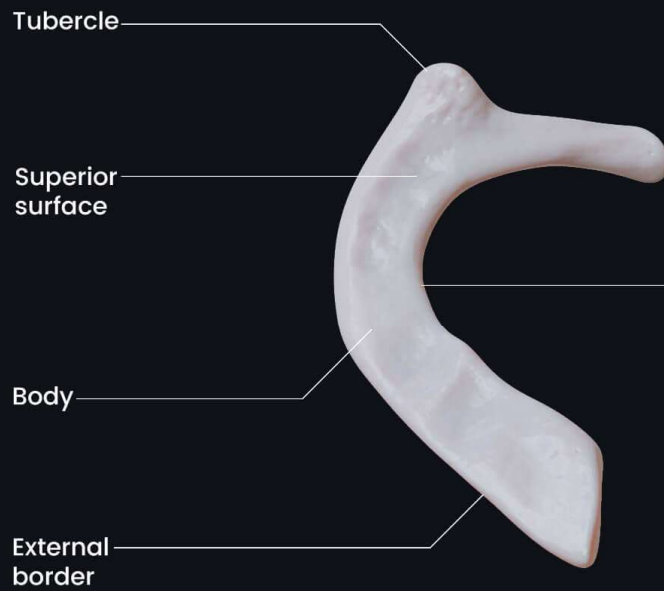

Anterior view

Internal border

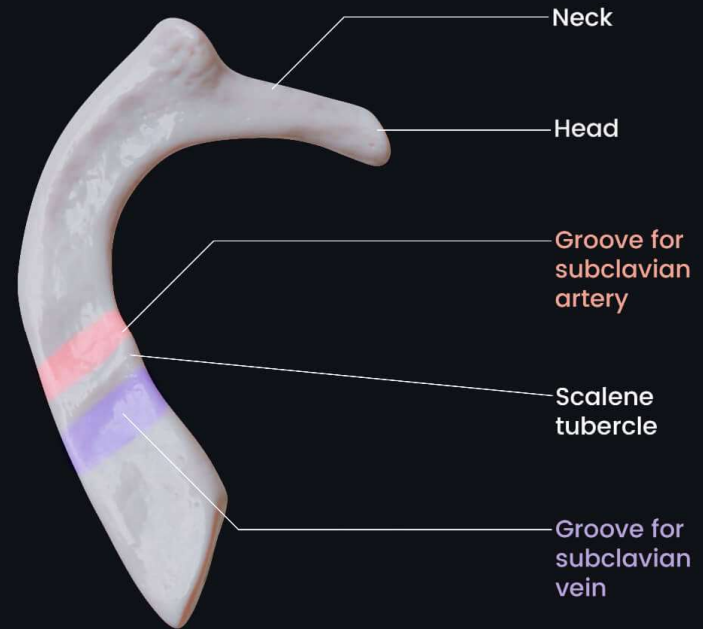

Superior view

Copyrights © 2022 Anatomy Next, Inc. All rights reserved www.anatomy.app



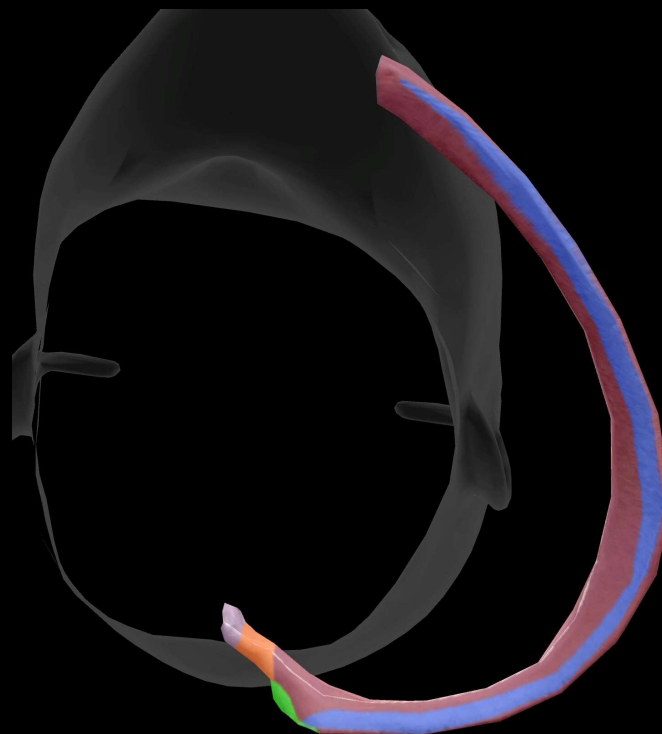

Second rib



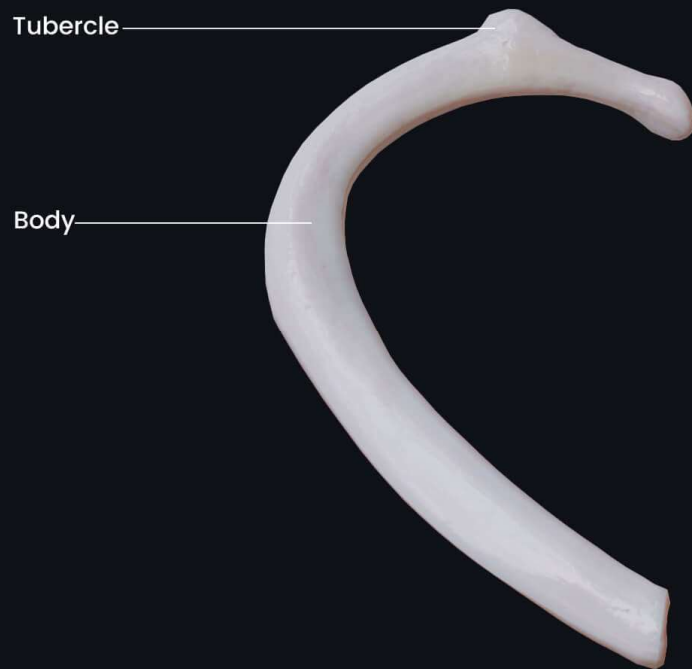

Anterior view



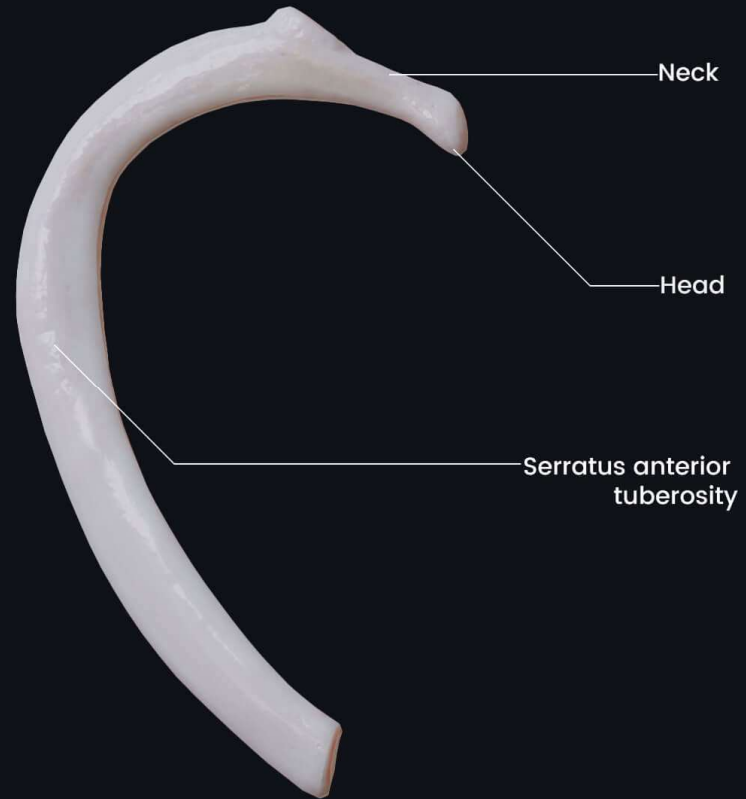

Superior view

Atypical rib (10th rib)

Head

Angle

Costal groove

Internal surface

Articular facet
of head

External
surface

Neck

Anterior view

Superior view

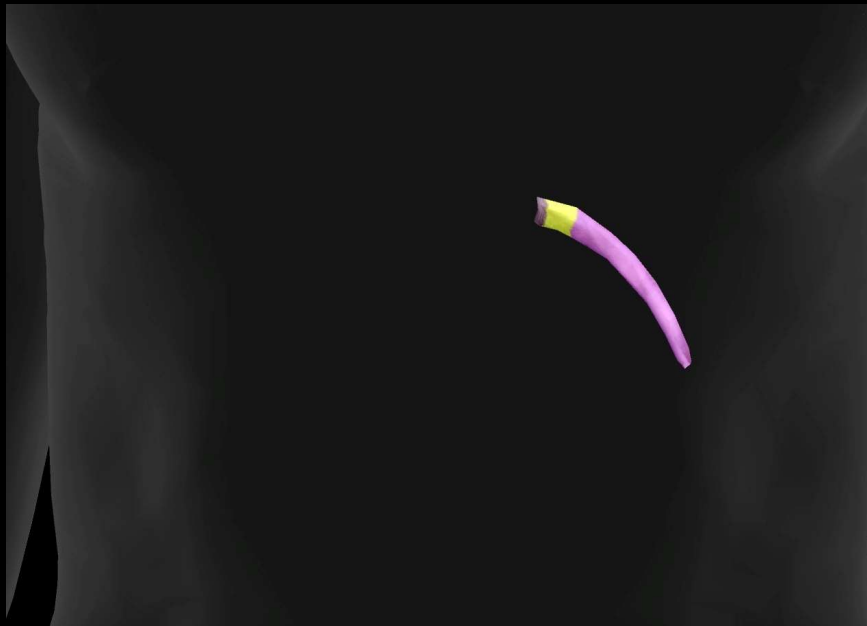

Atypical ribs (11-12)

Anterior view

Ribs Anatomy



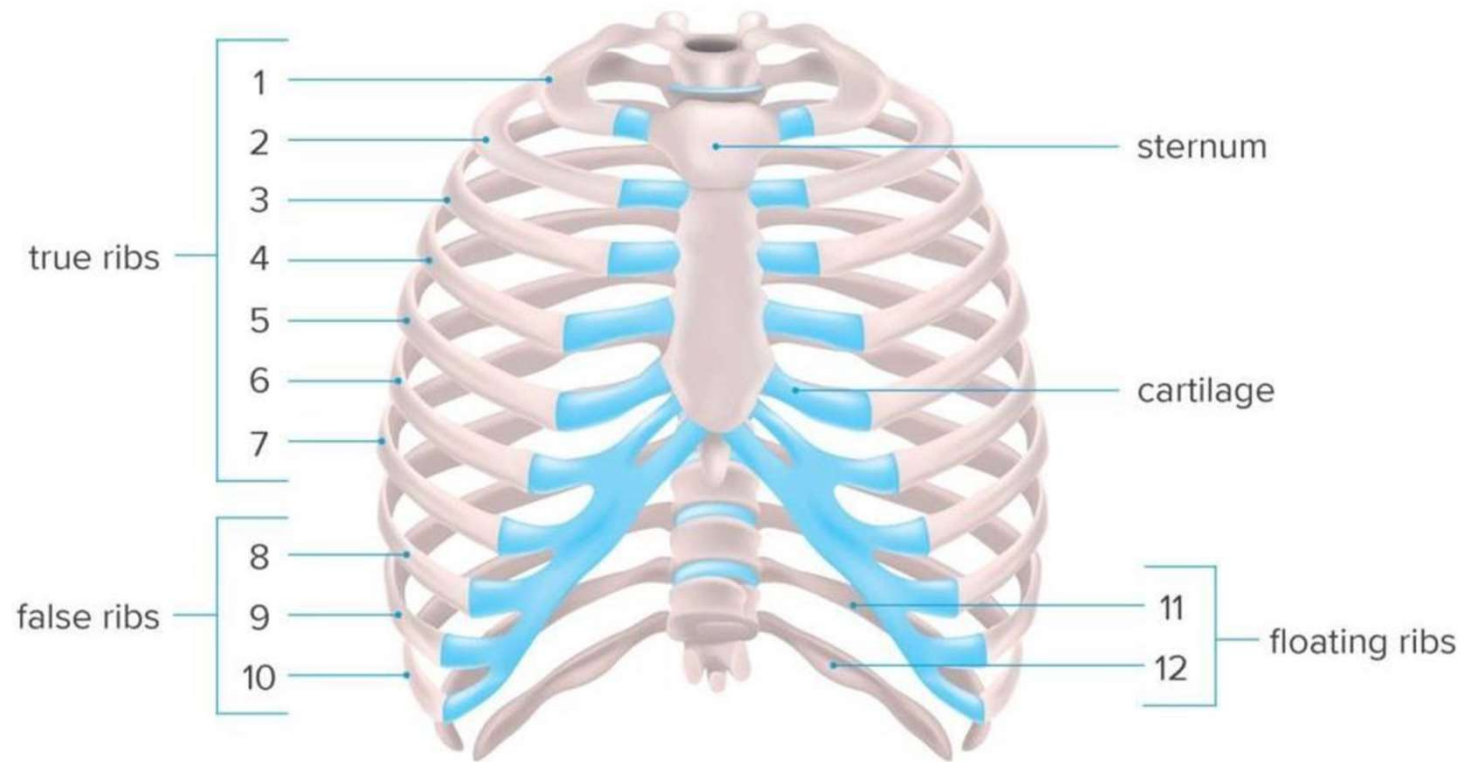

Spine
Anterior view



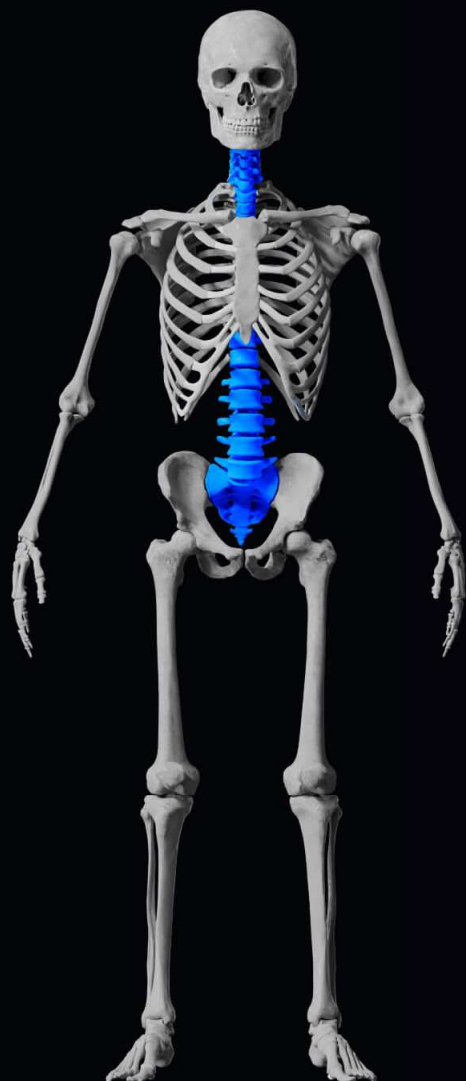

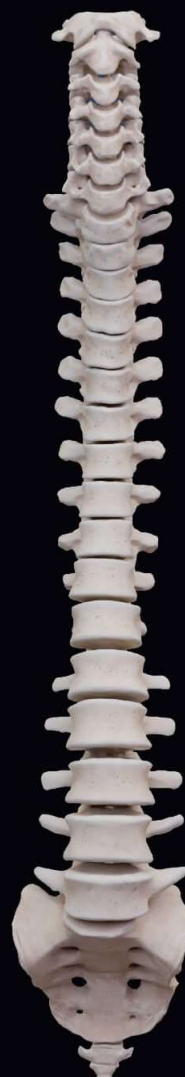

Spine



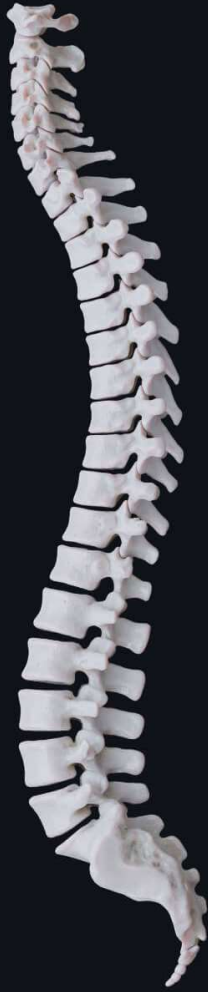

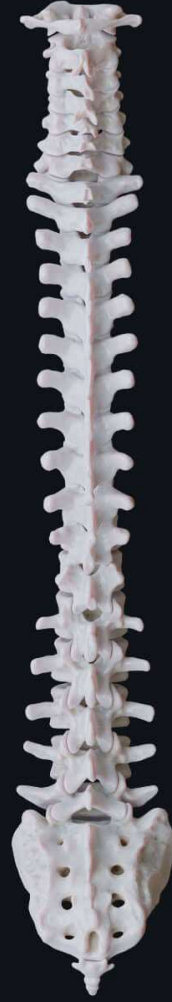

Spine



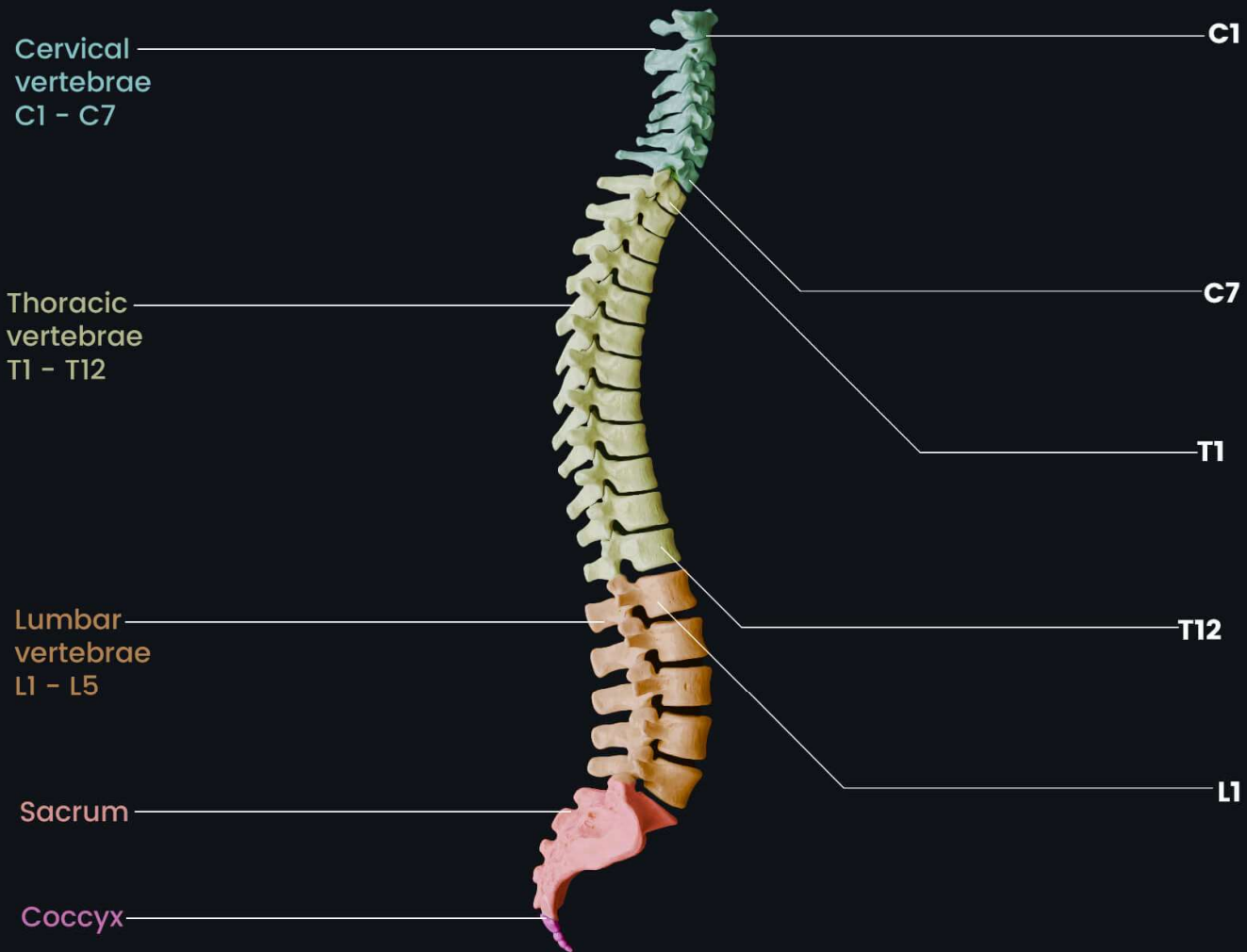

Typical cervical vertebra (C3 - C5)

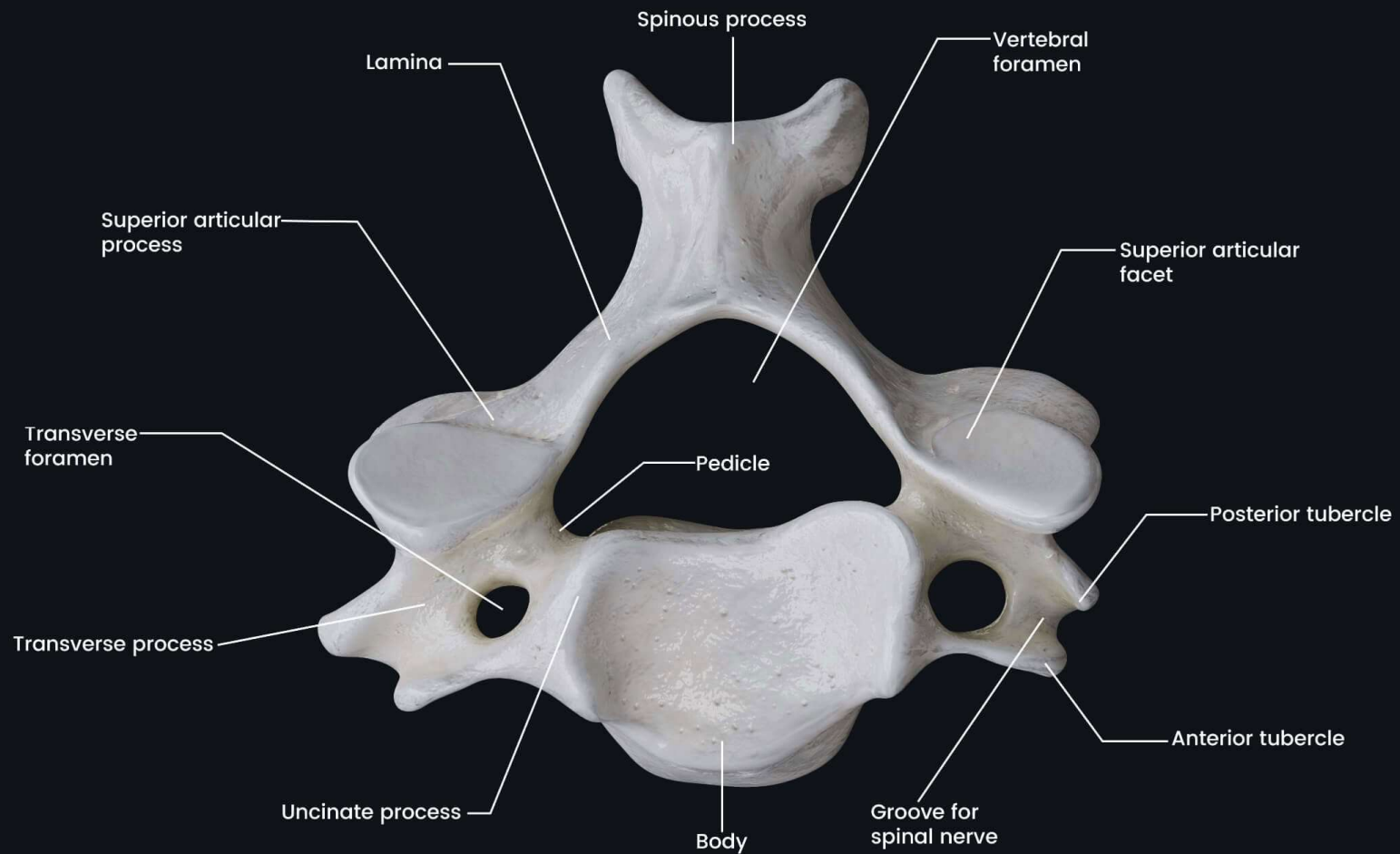

Atlas (C1)



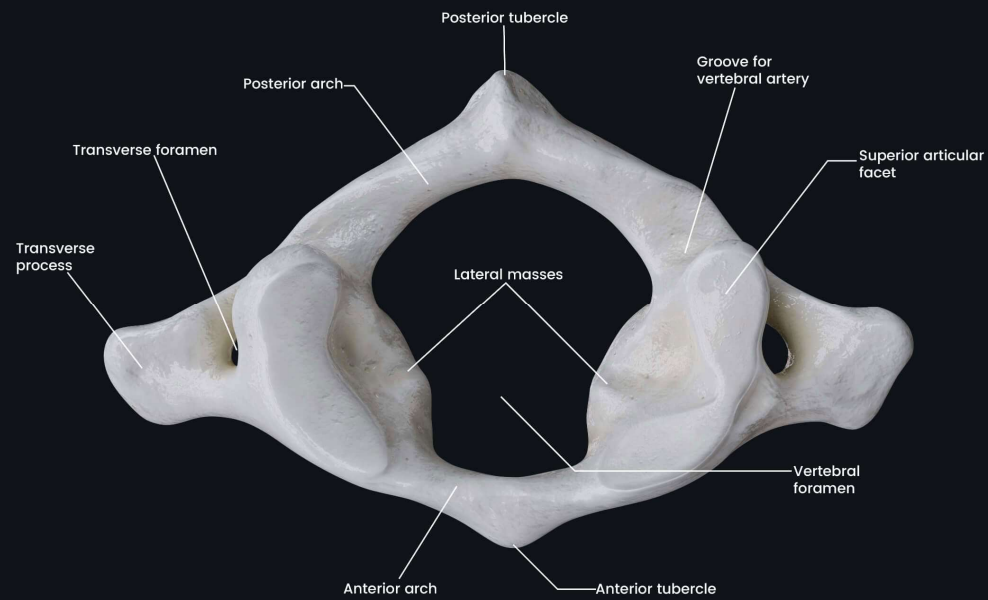

Superior view

Atlas (C1)

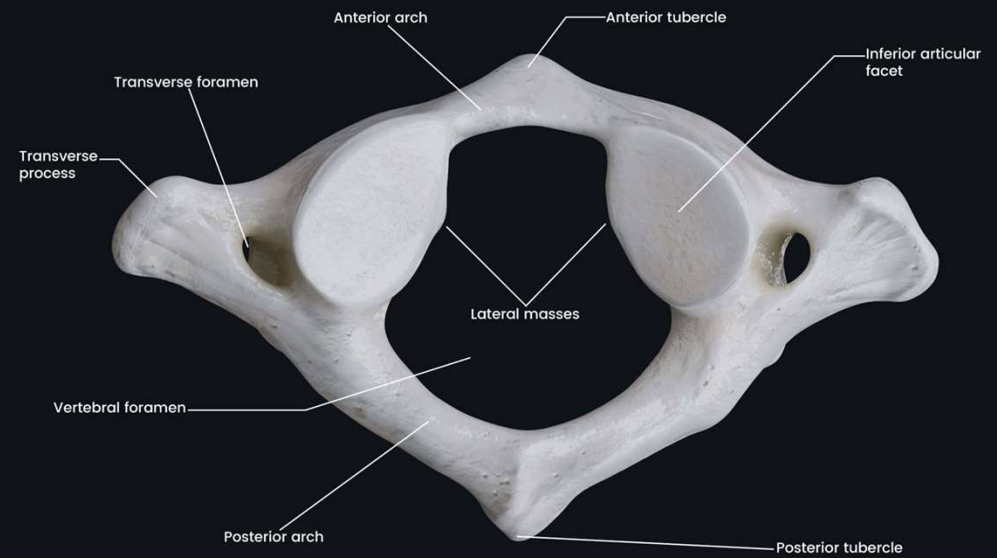

Inferior view

Copyrights © 2022 Anatomy Next, Inc. All rights reserved. www.anatomy.app

Copyrights © 2022 Anatomy Next, Inc. All rights reserved. www.anatomy.app

Axis (C2)



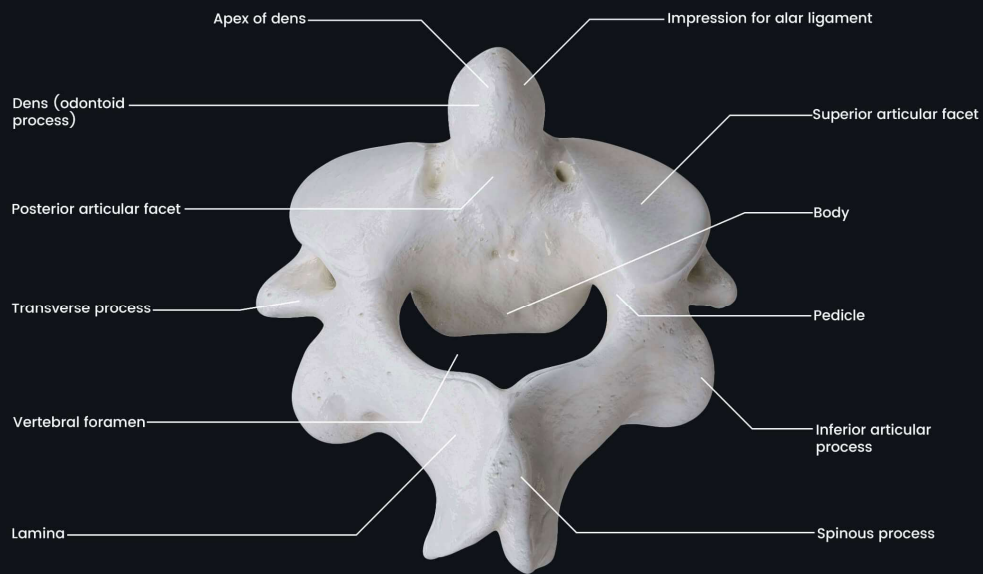

Posterior view

Axis (C2)

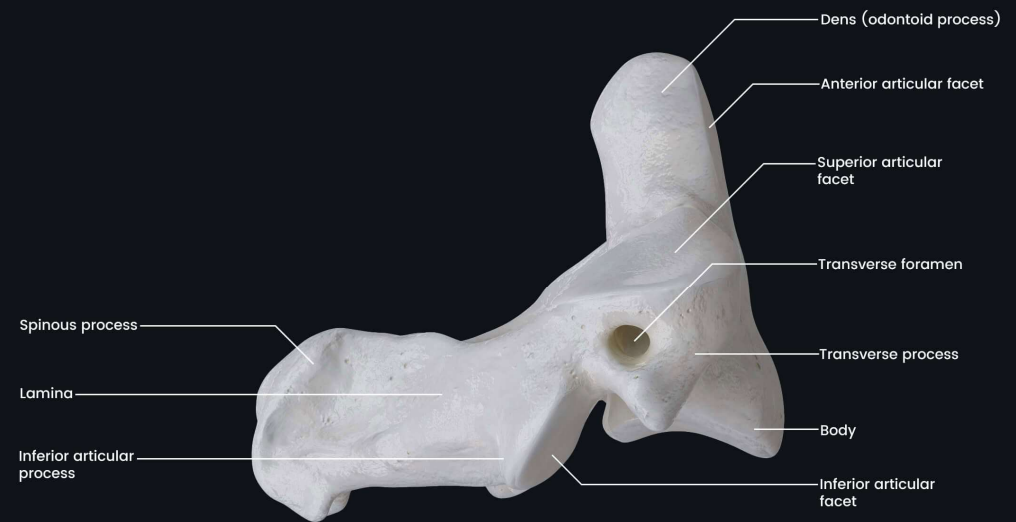

Lateral view

Copyrights © 2022 Anatomy Next, Inc. All rights reserved. www.anatomy.app

Copyrights © 2022 Anatomy Next, Inc. All rights reserved. www.anatomy.app

Atypical cervical vertebra (C6)



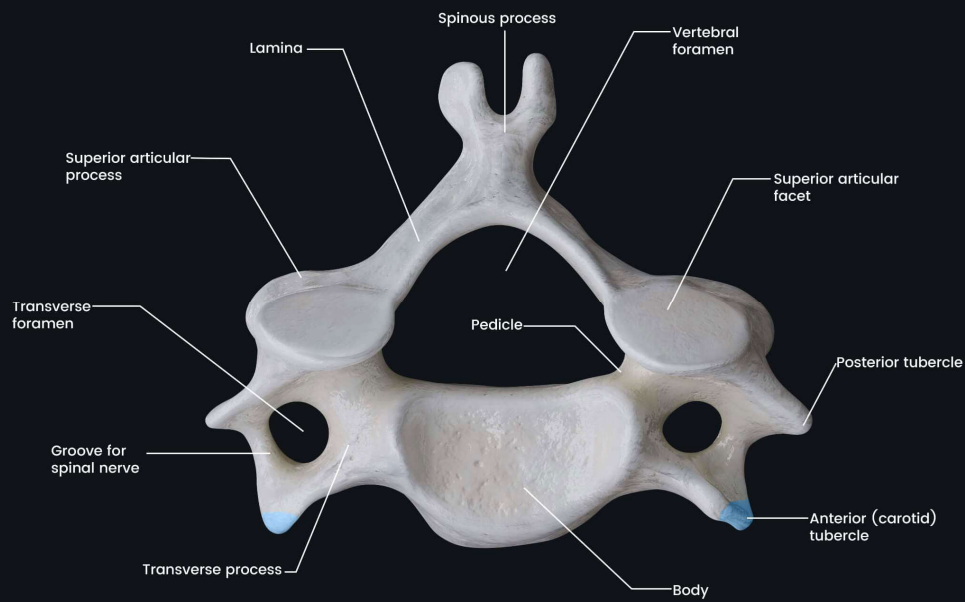

Superior view

Atypical cervical vertebra (C6)



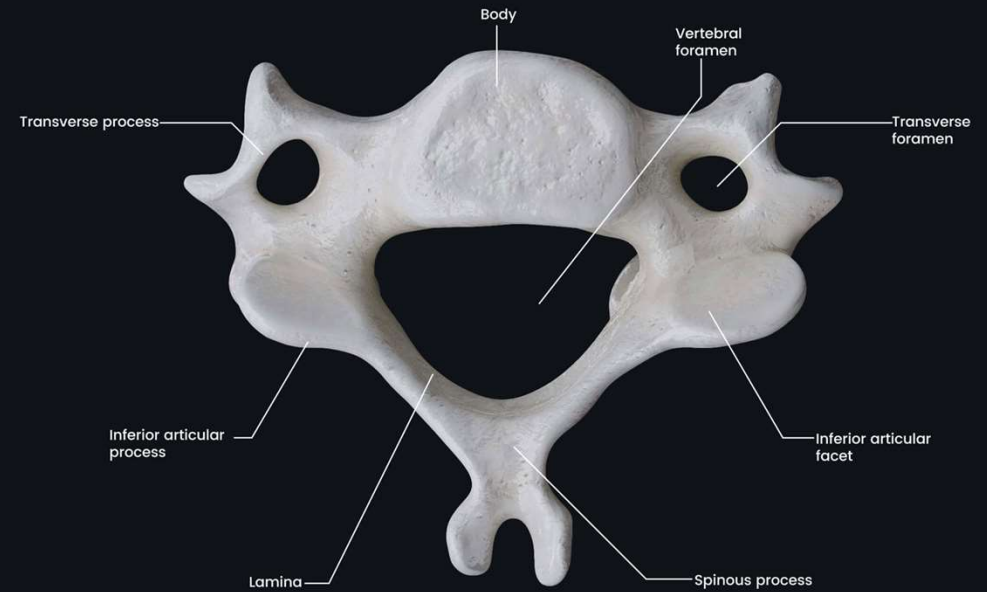

Inferior view

Atypical cervical vertebra (C7)



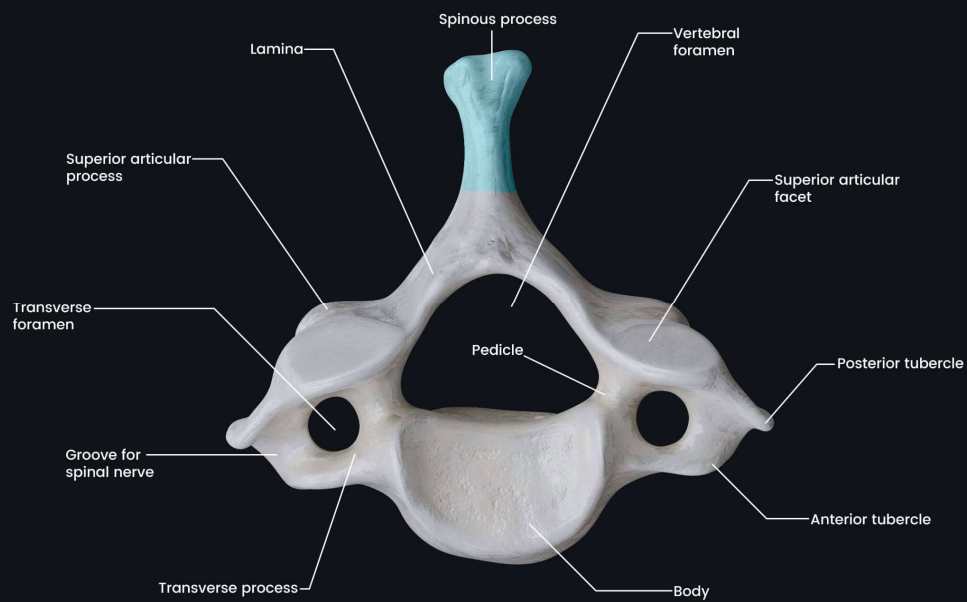

Superior view

Atypical cervical vertebra (C7)



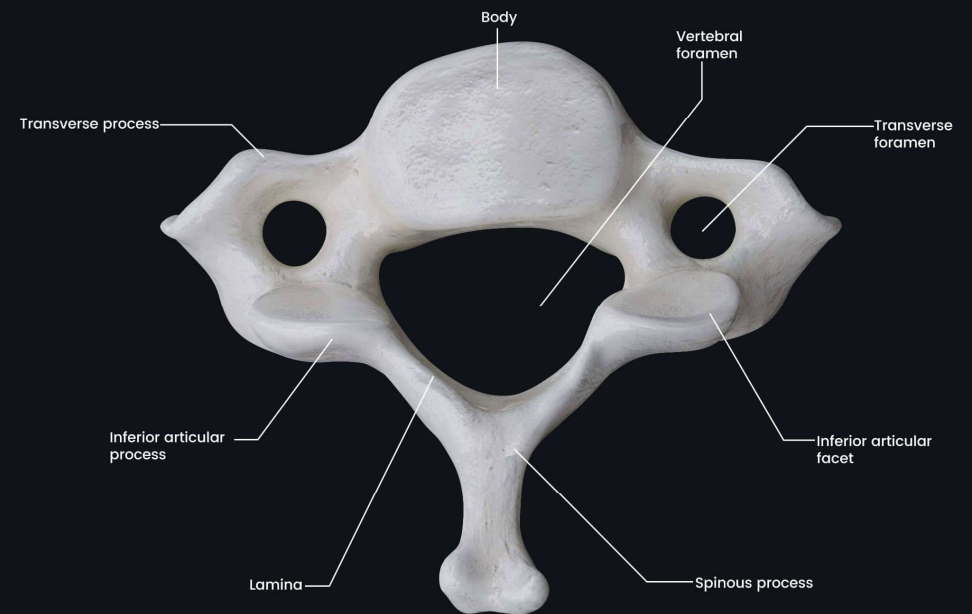

Inferior view

Typical thoracic vertebra (T5)



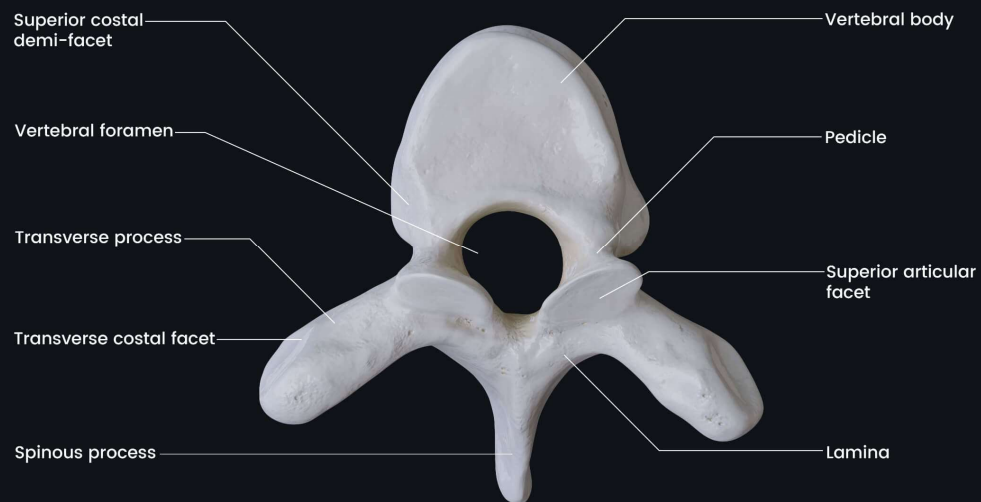

Superior view

Typical thoracic vertebra (T5)

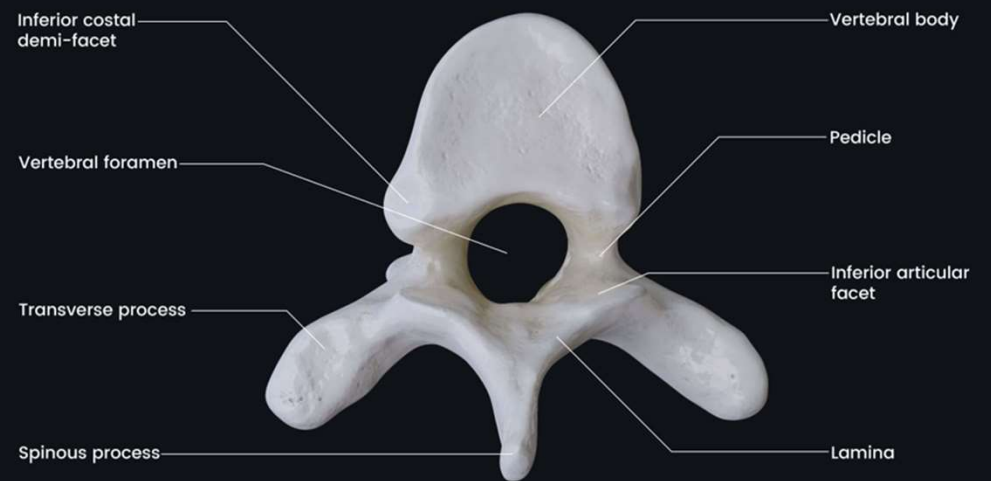

Inferior view

Copyrights © 2022 Anatomy Next, Inc. All rights reserved. www.anatomy.app

Copyrights © 2022 Anatomy Next, Inc. All rights reserved. www.anatomy.app

Atypical thoracic vertebra (T1)



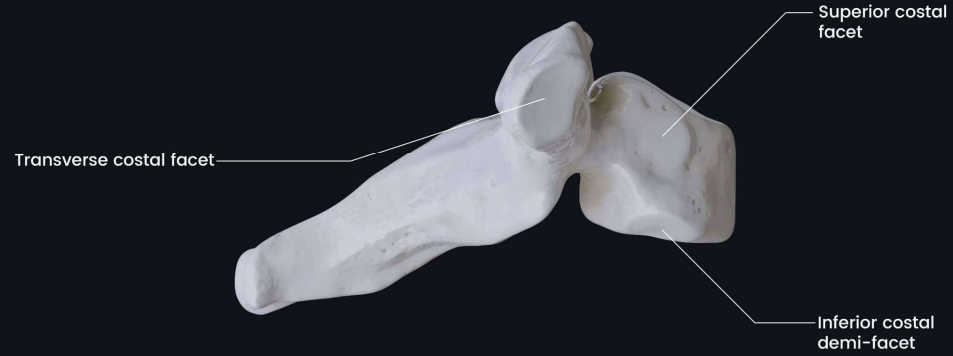

Lateral view

Atypical thoracic vertebra (T10)

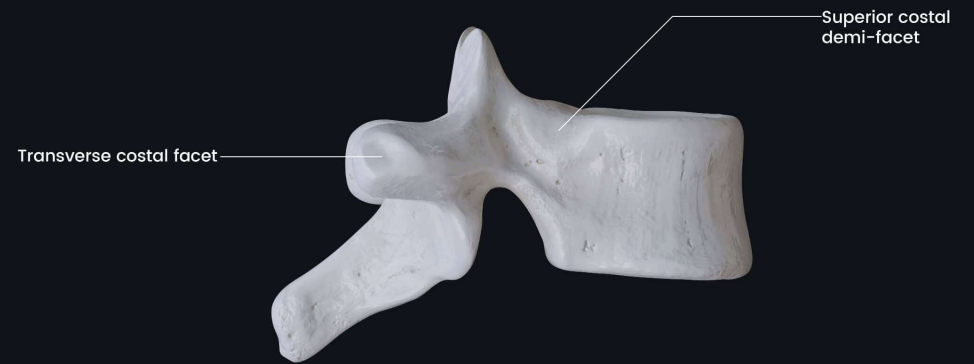

Lateral view

Copyrights © 2022 Anatomy Next, Inc. All rights reserved. www.anatomy.app

Copyrights © 2022 Anatomy Next, Inc. All rights reserved. www.anatomy.app

Atypical thoracic vertebra (T11)



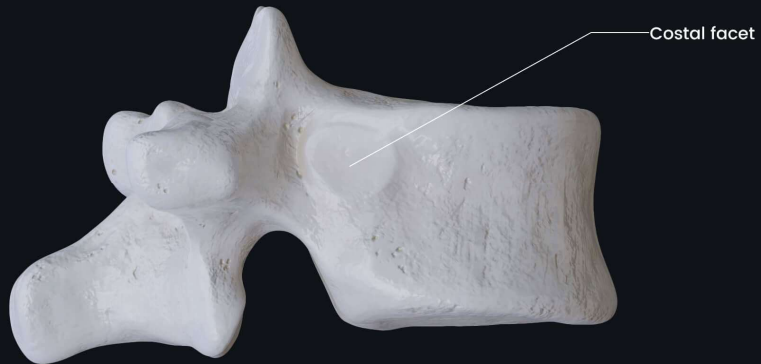

Copyrights © 2022 Anatomy Next, Inc. All rights reserved. www.anatomy.app

Atypical thoracic vertebra (T12)



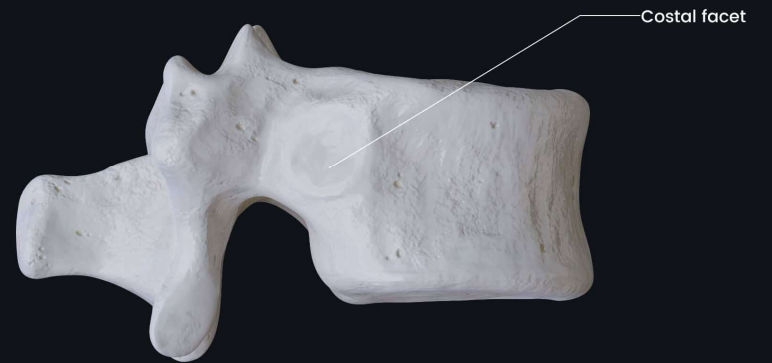

Copyrights © 2022 Anatomy Next, Inc. All rights reserved. www.anatomy.app

Typical lumbar vertebrae (L1-L4)



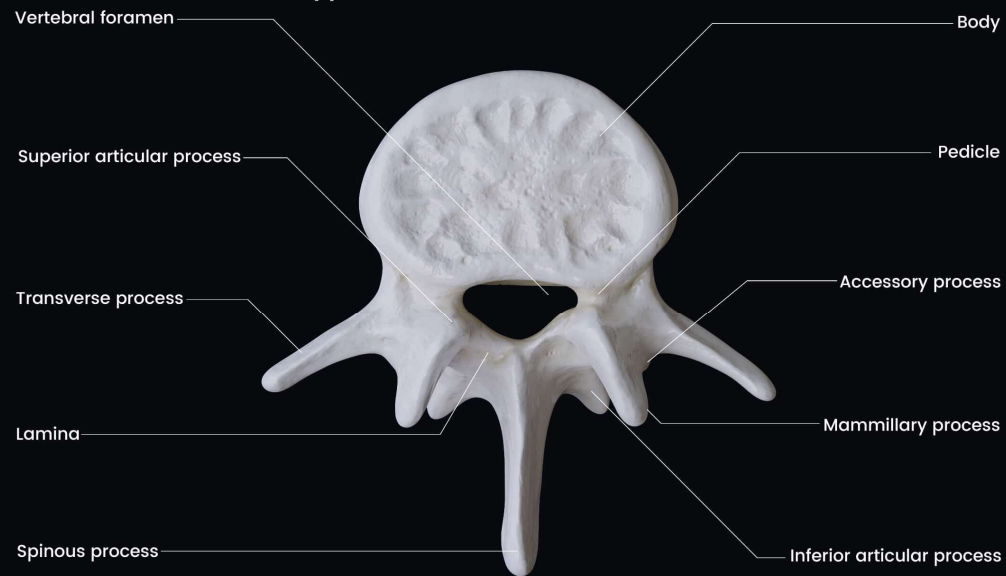

Superior view

Typical lumbar vertebrae (L1-L4)



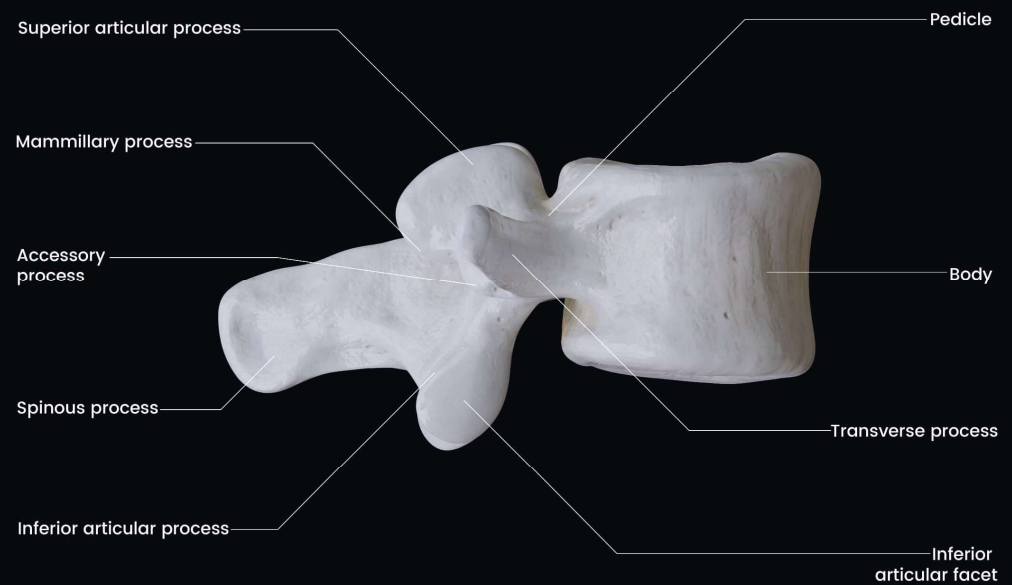

Lateral view

Copyrights © 2022 Anatomy Next, Inc. All rights reserved. www.anatomy.app

Copyrights © 2022 Anatomy Next, Inc. All rights reserved. www.anatomy.app