Skeleton of the upper limb

Clavicle



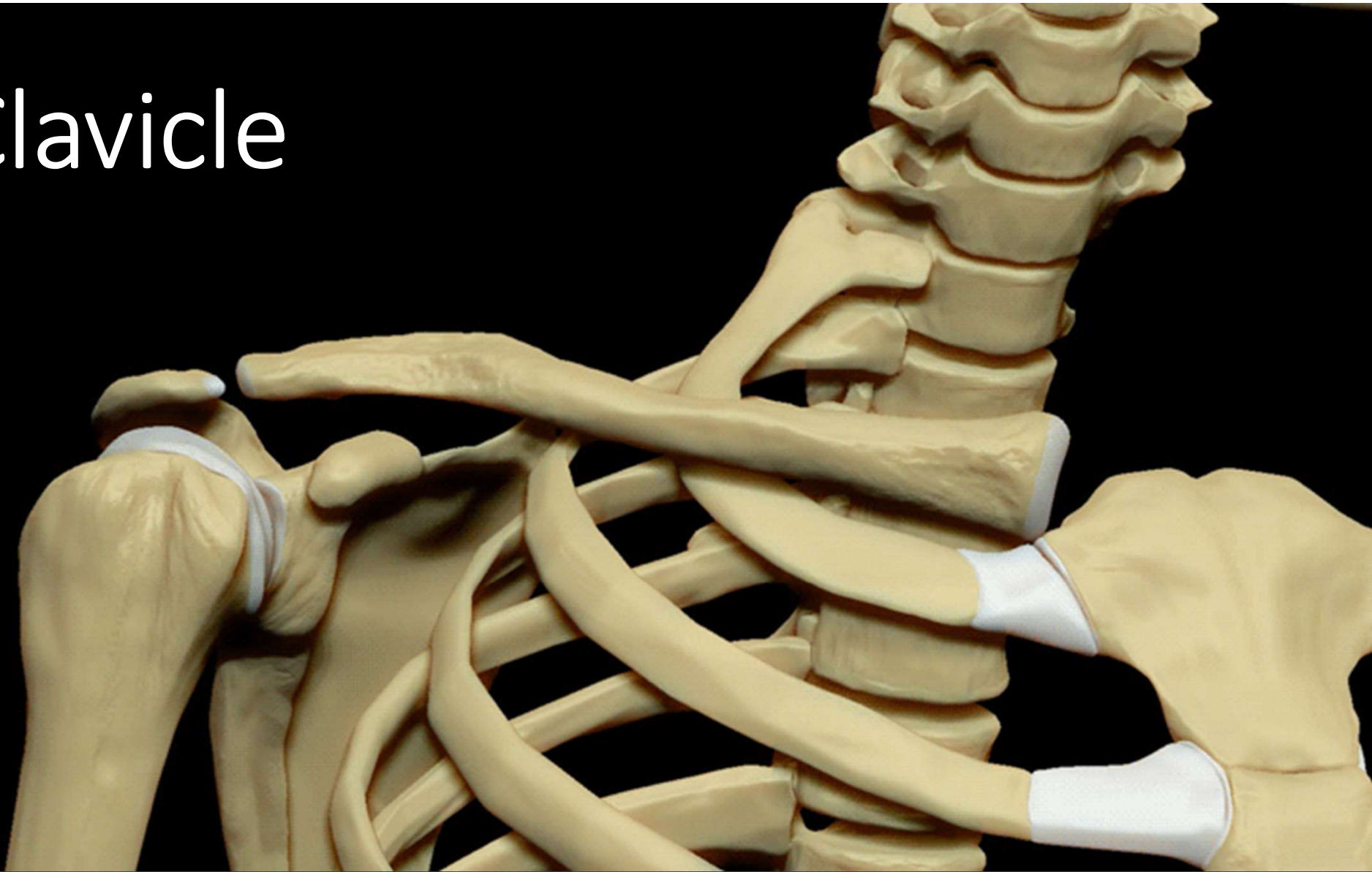

Scapula



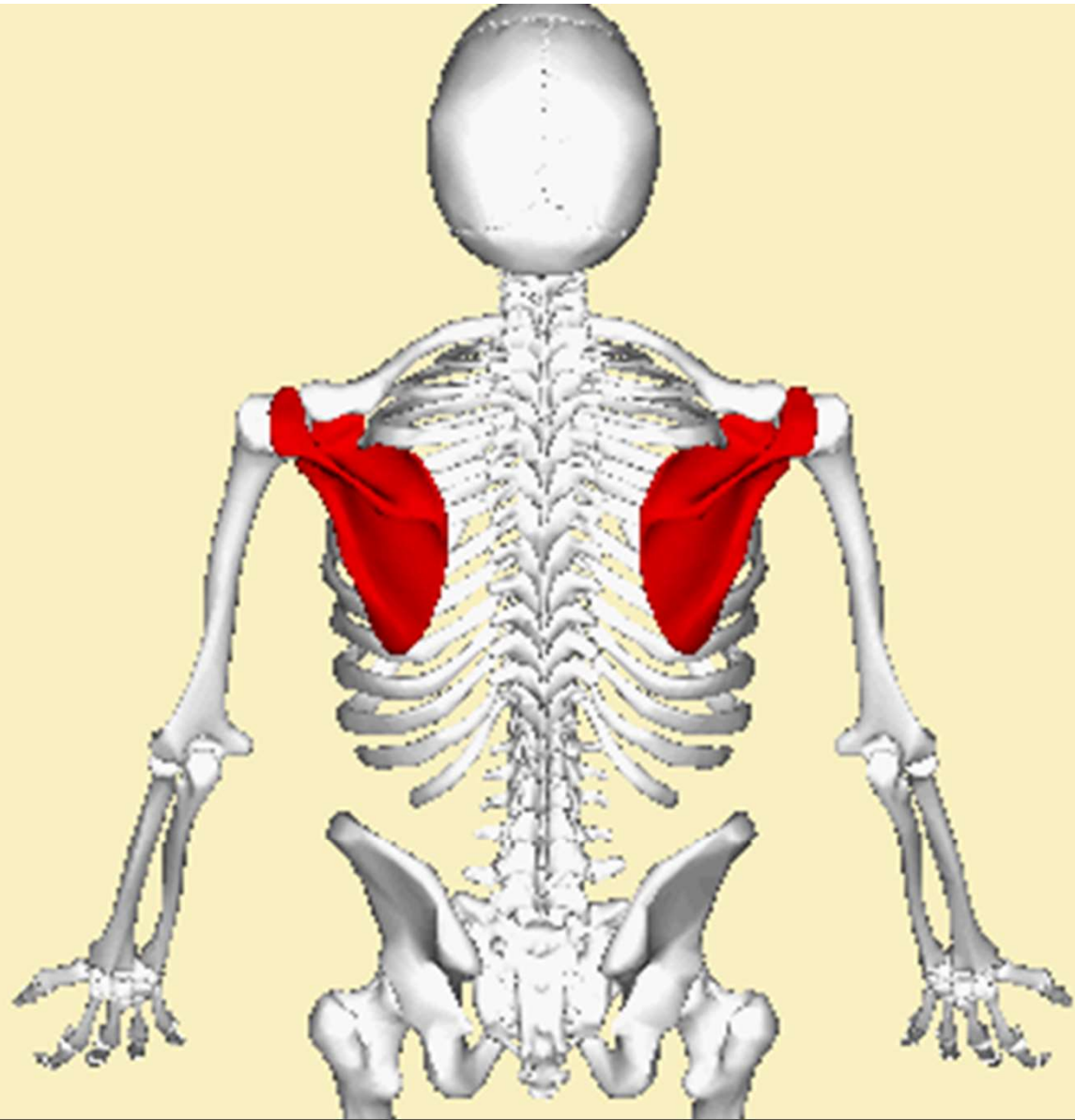

Anterior View



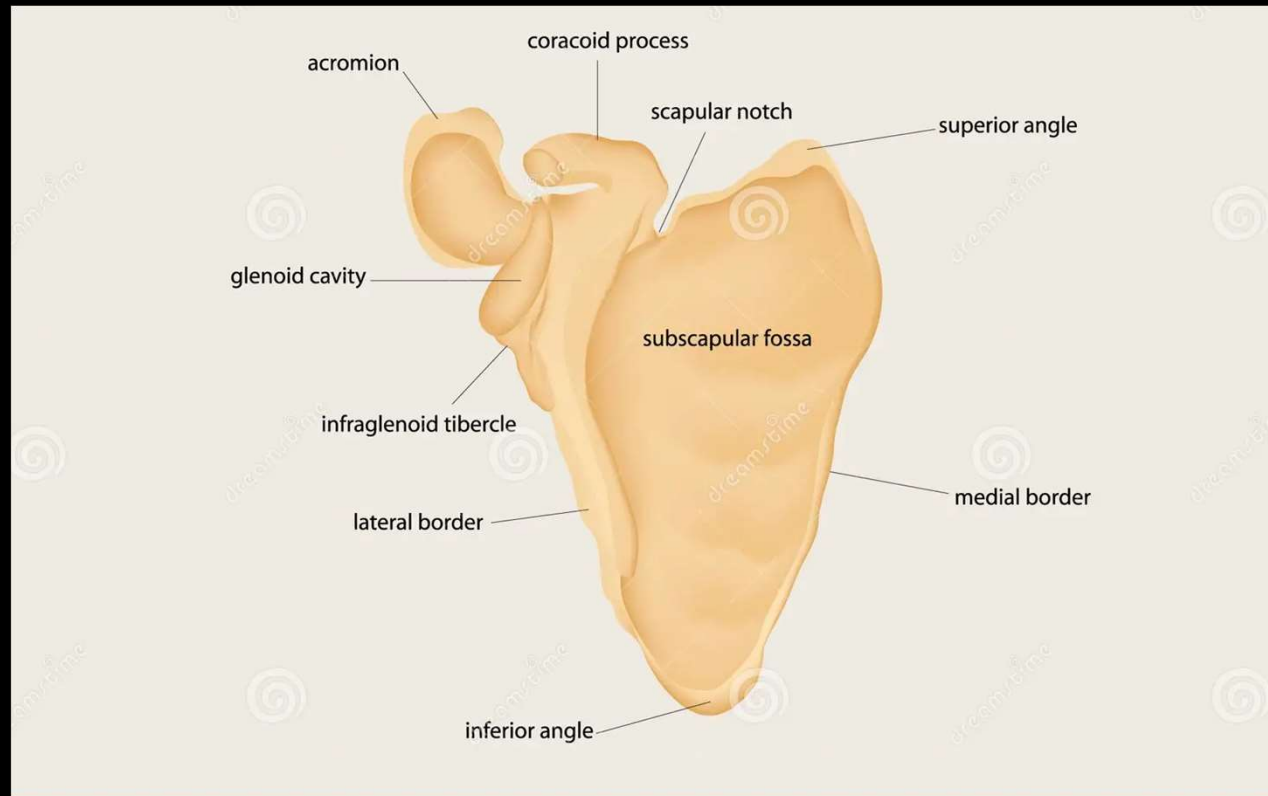

Lateral View



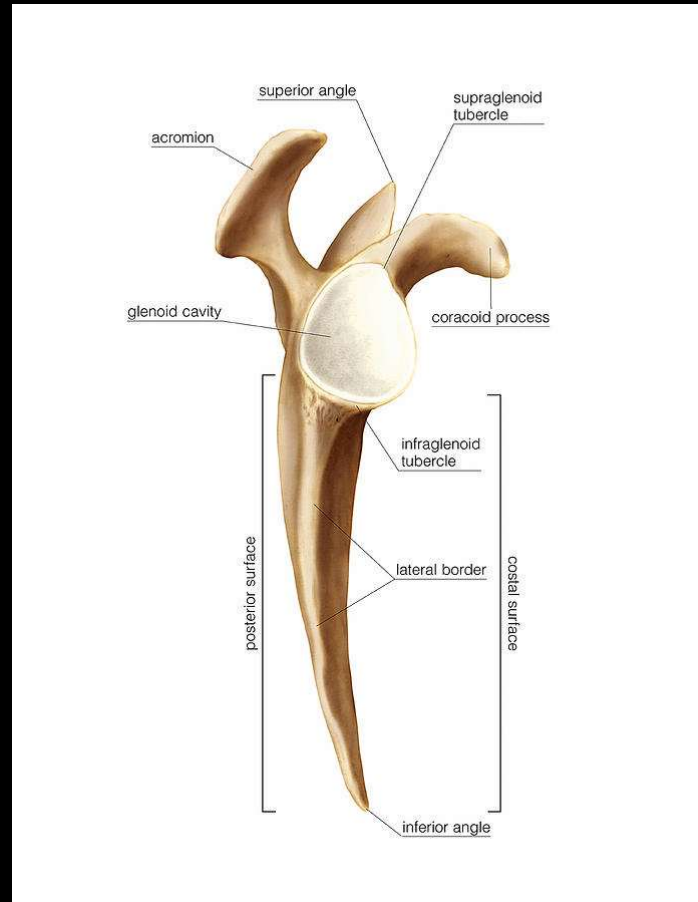

Posterior View



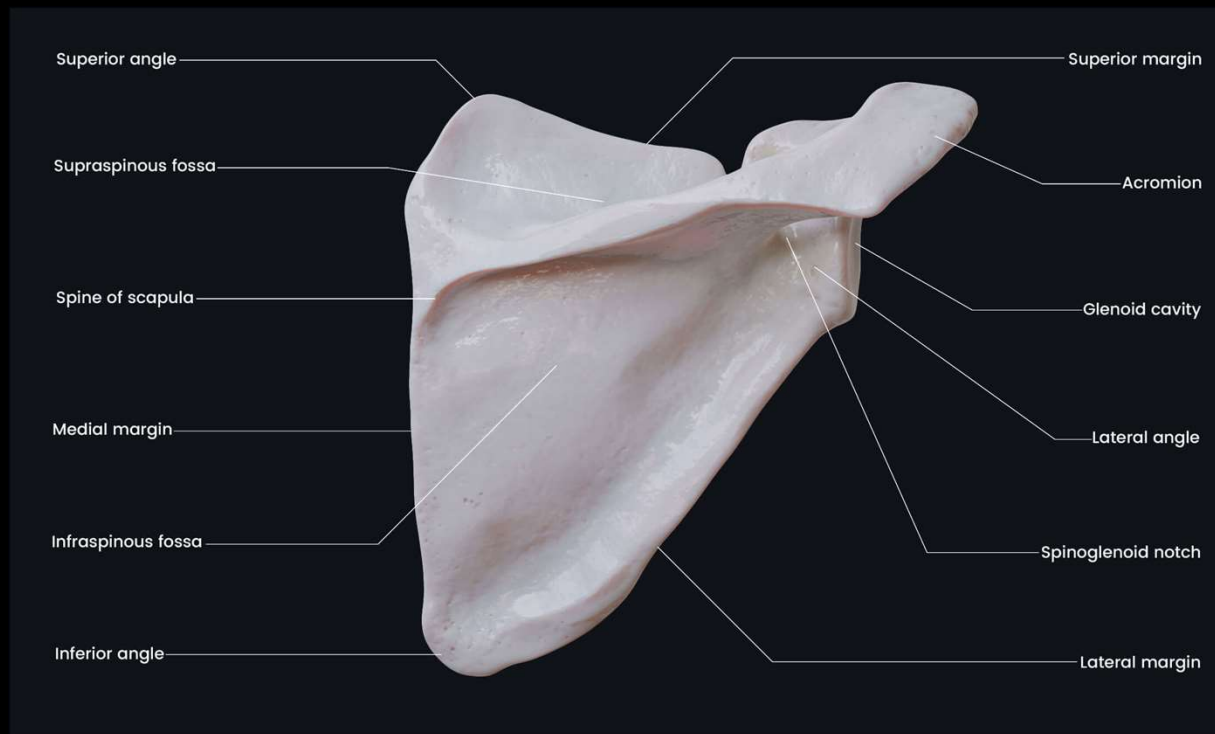

Humerus



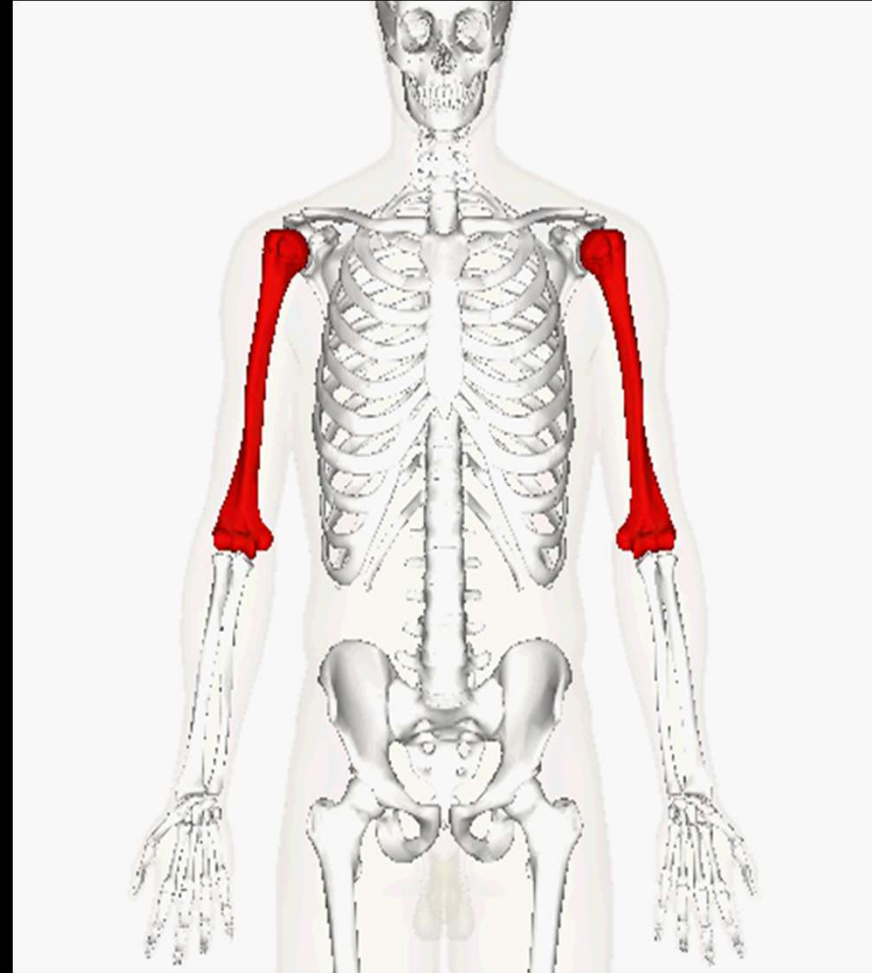

Anterior View



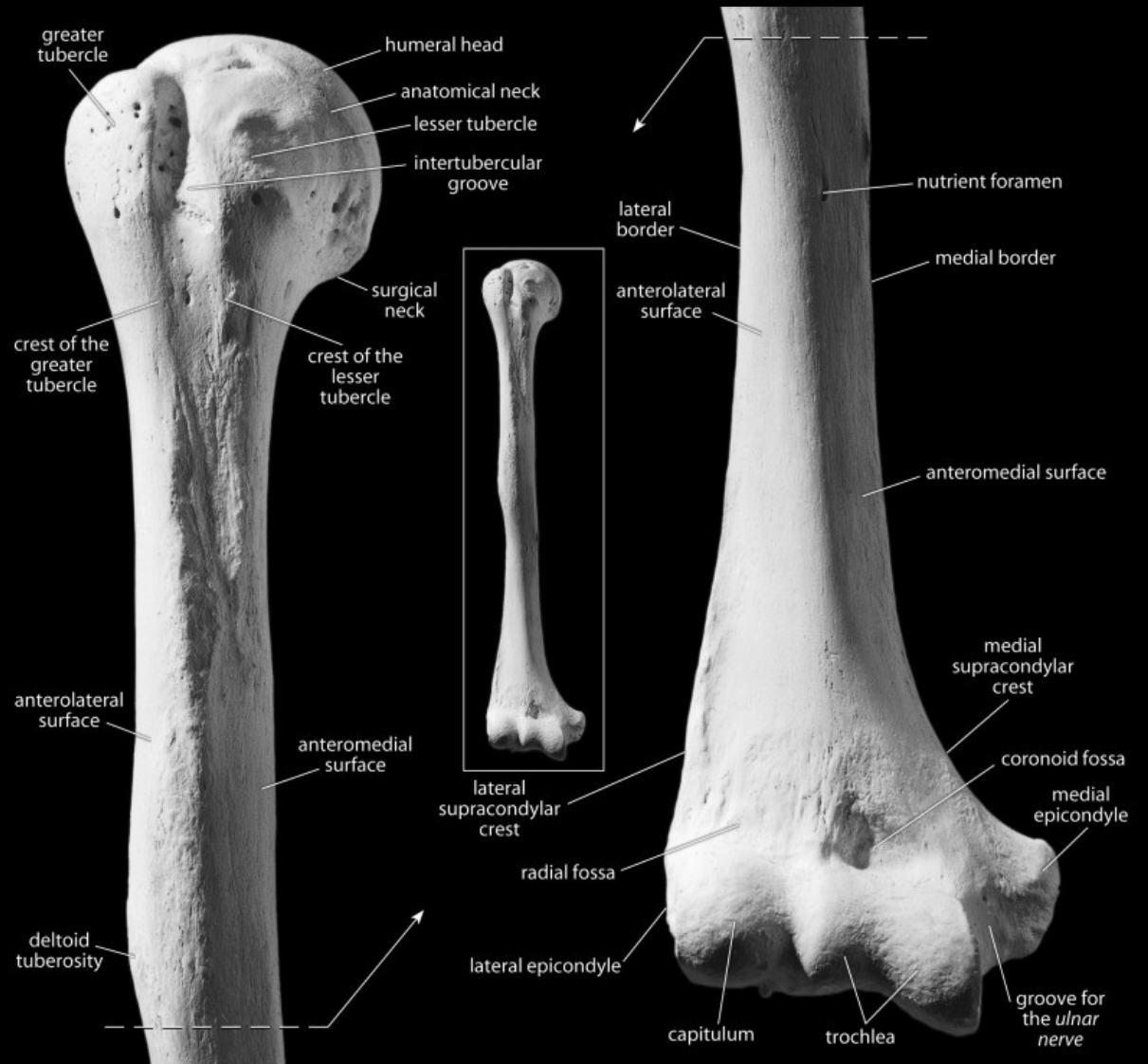

Posterior View



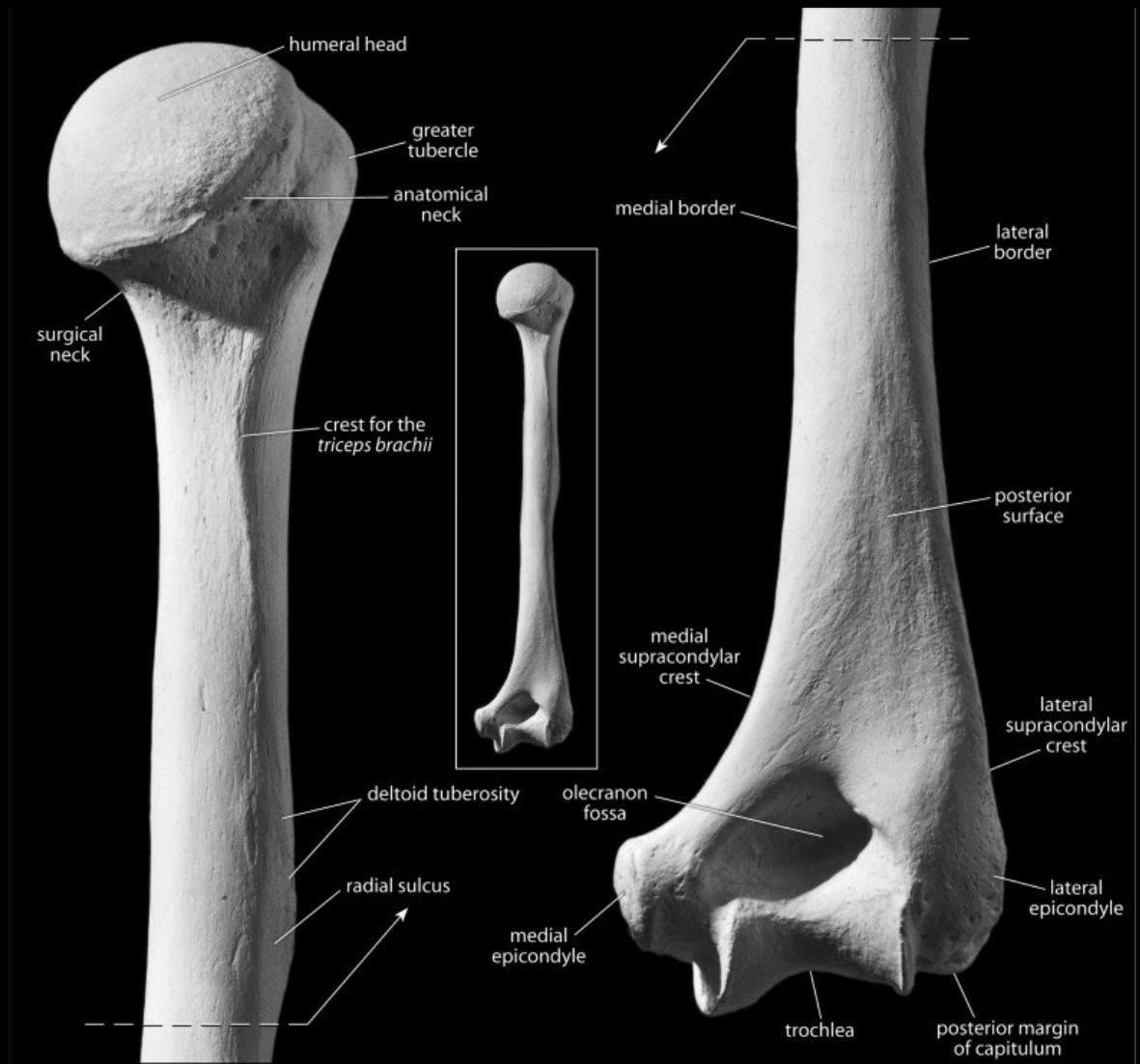

Sternoclavicular Joint : SC Joint



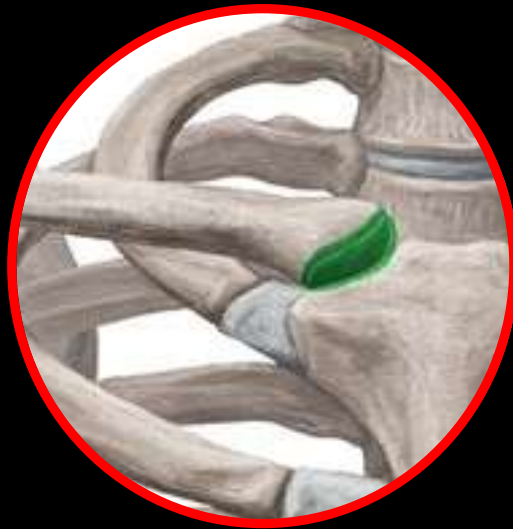

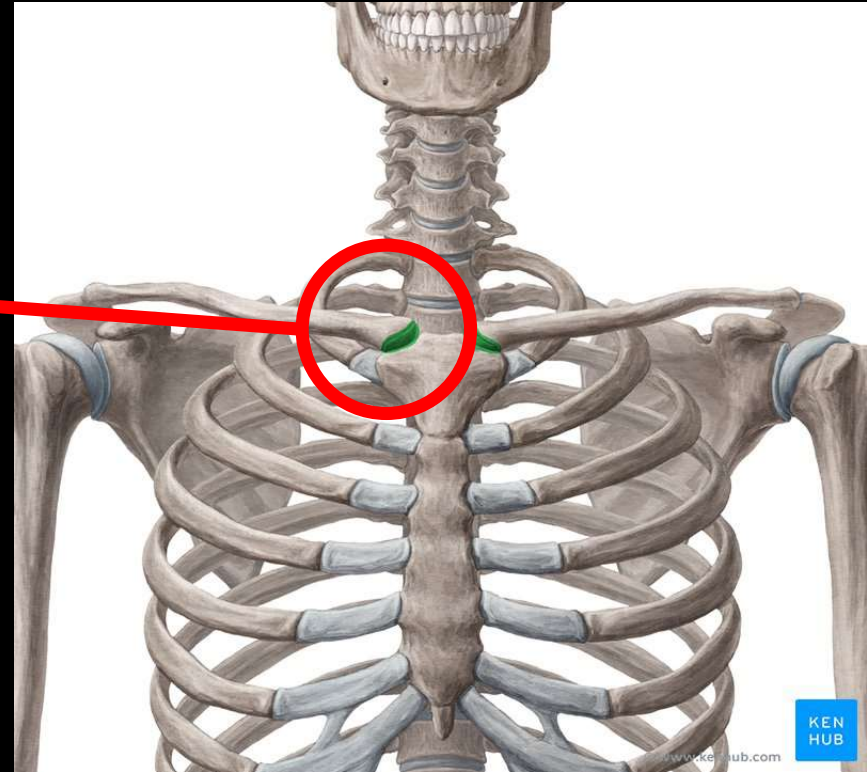

Acromioclavicular Joint : AC Joint



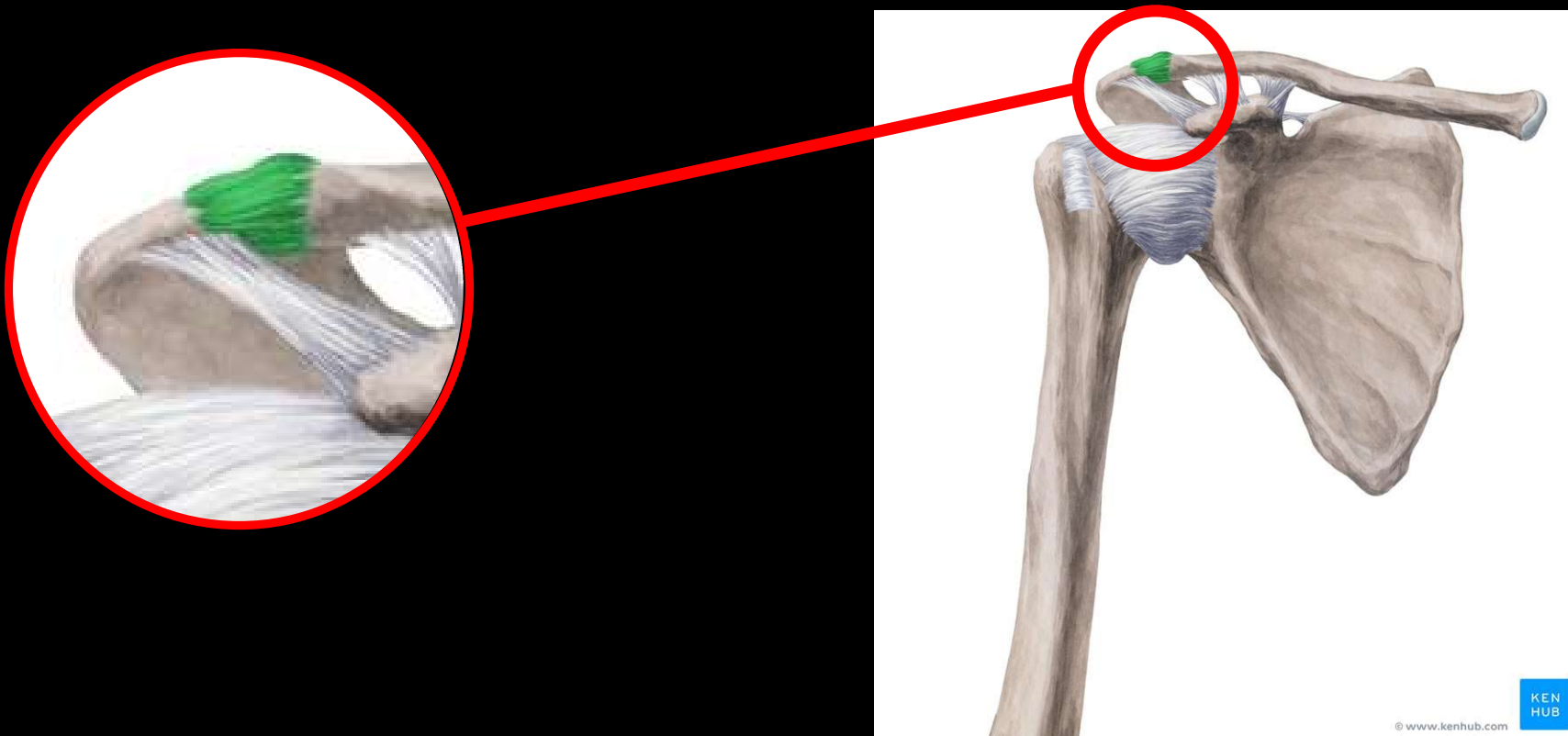

Shoulder Joint:



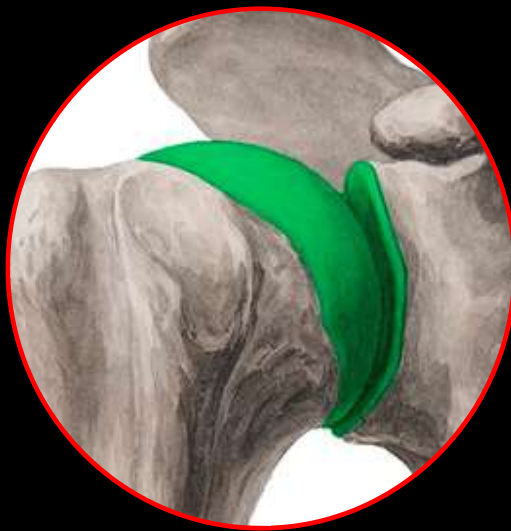

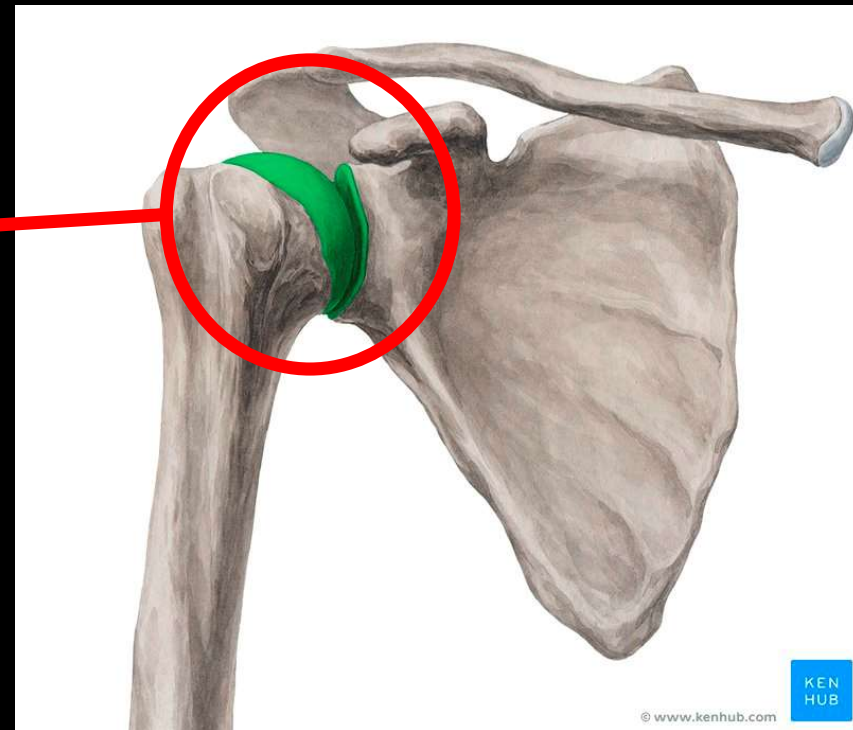

Forearm :



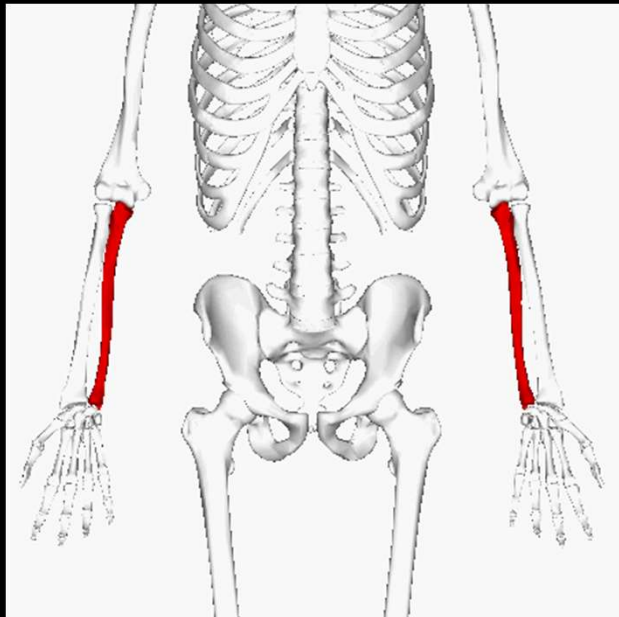

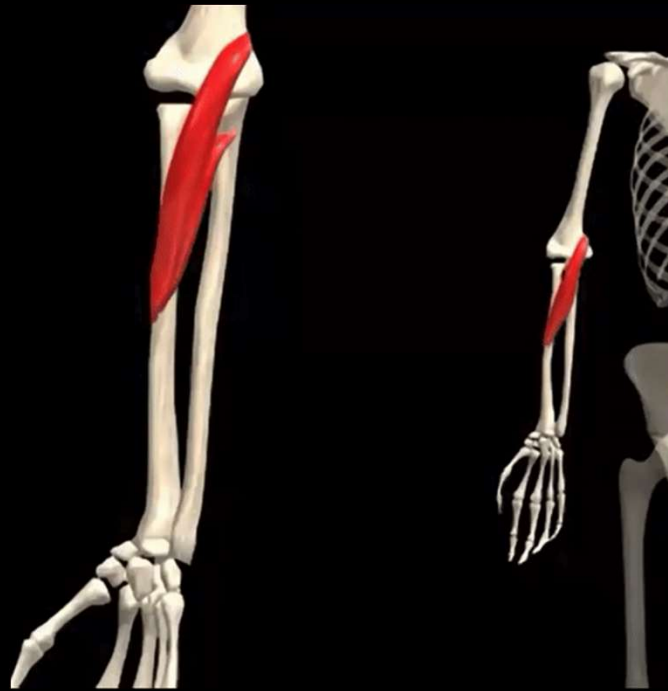

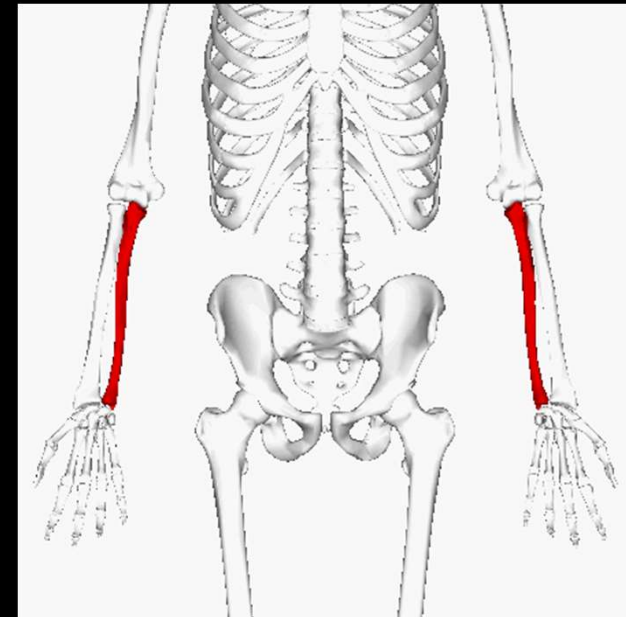

Radius :

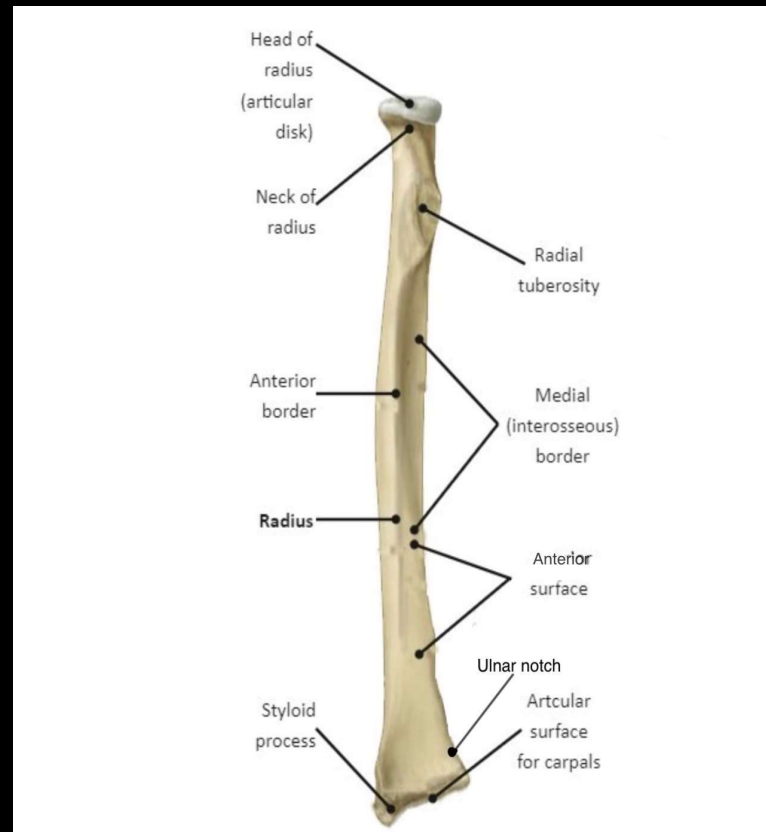

Ulna :

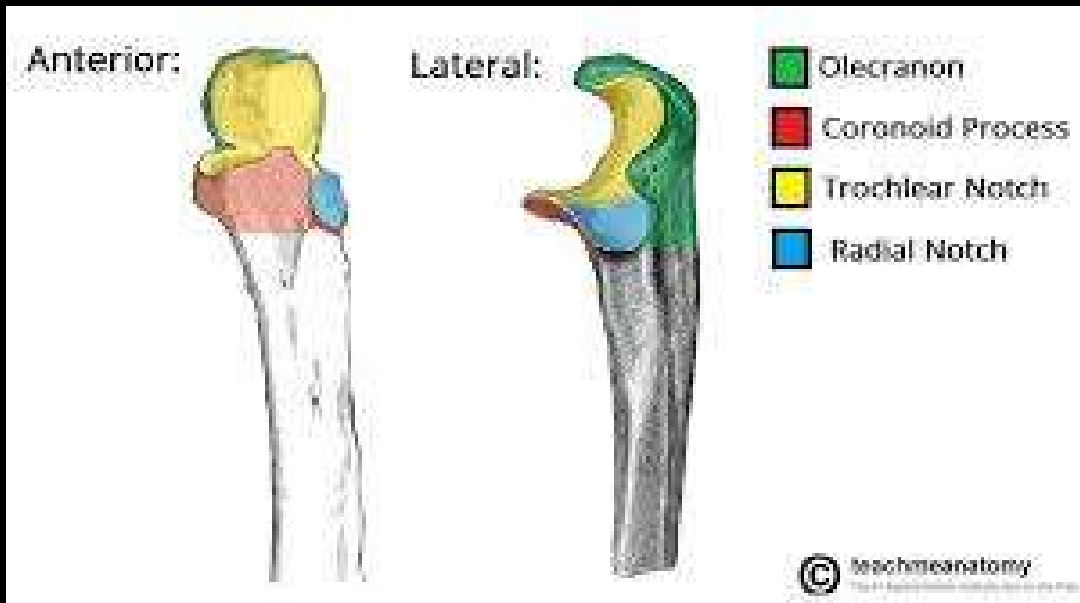

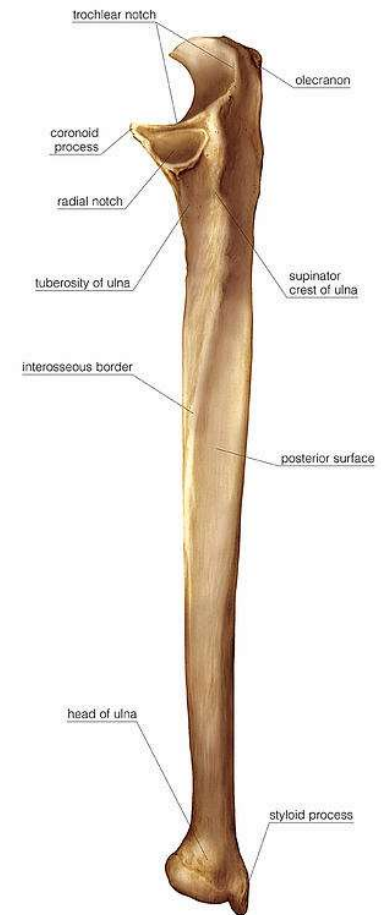

Proximal And Distal RUJ :

ULNA ANATOMY



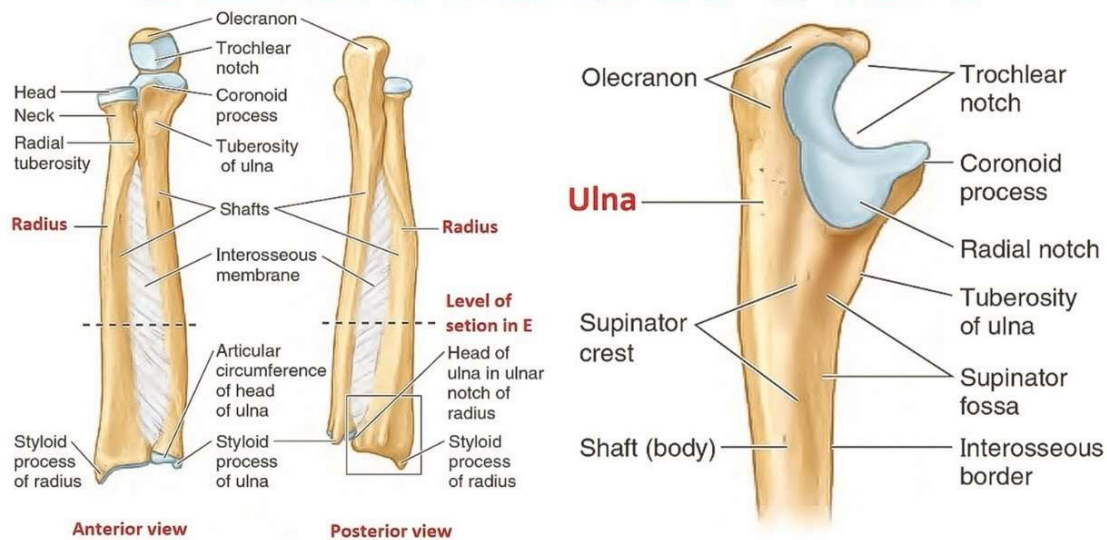

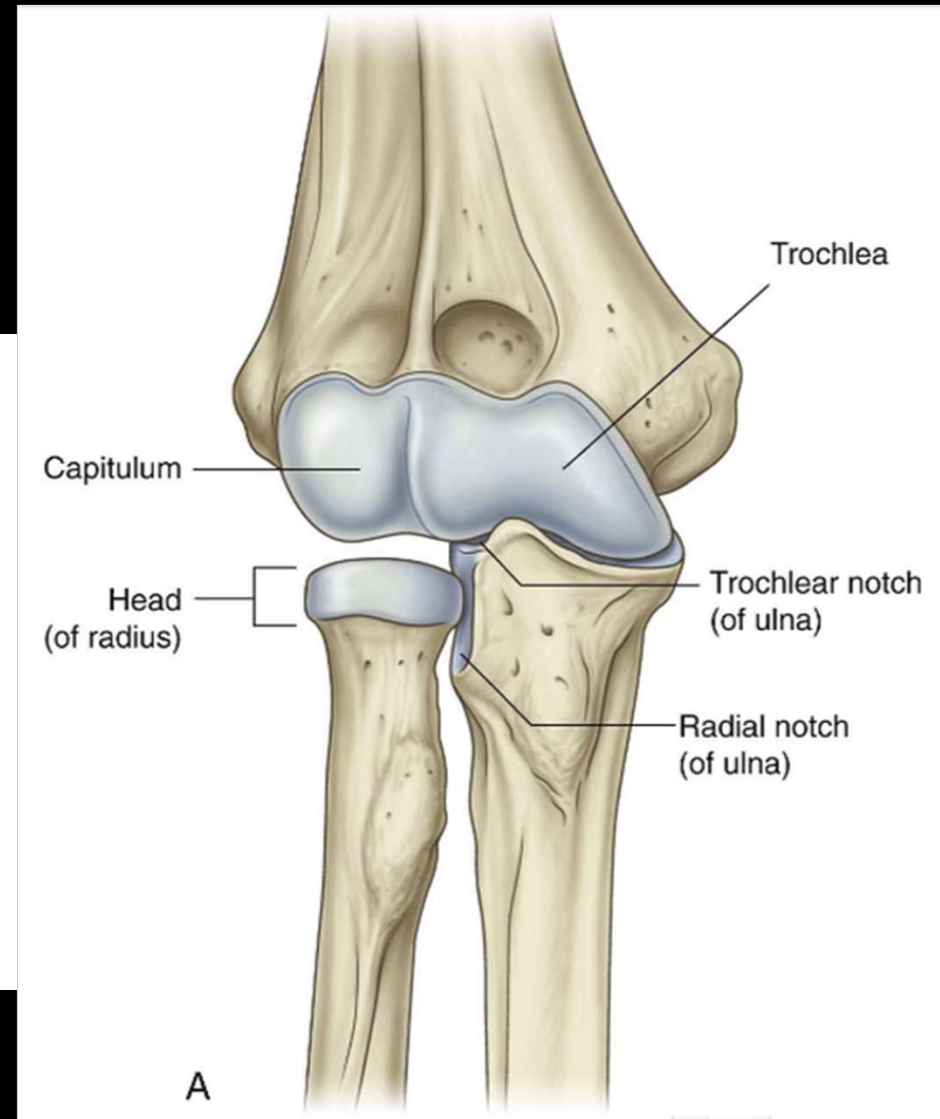

Radiocarpal Joint :



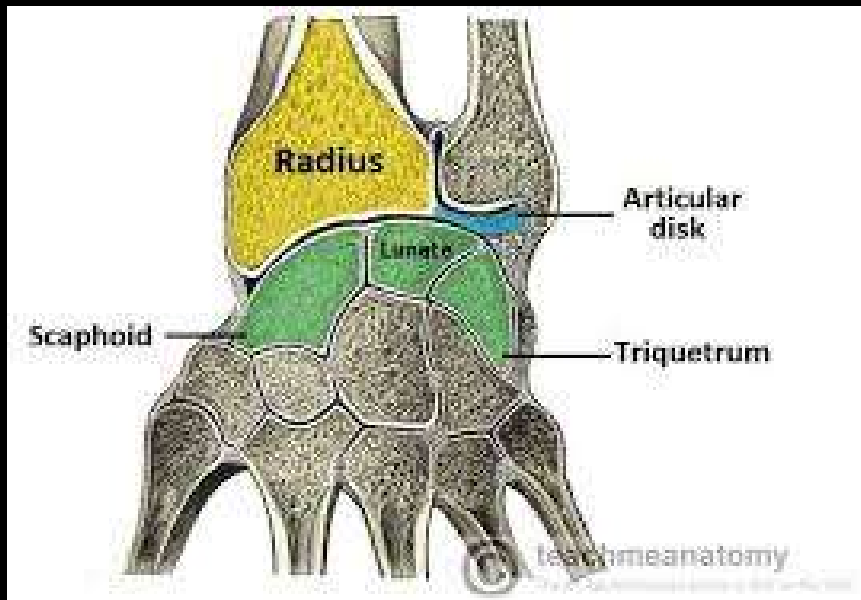

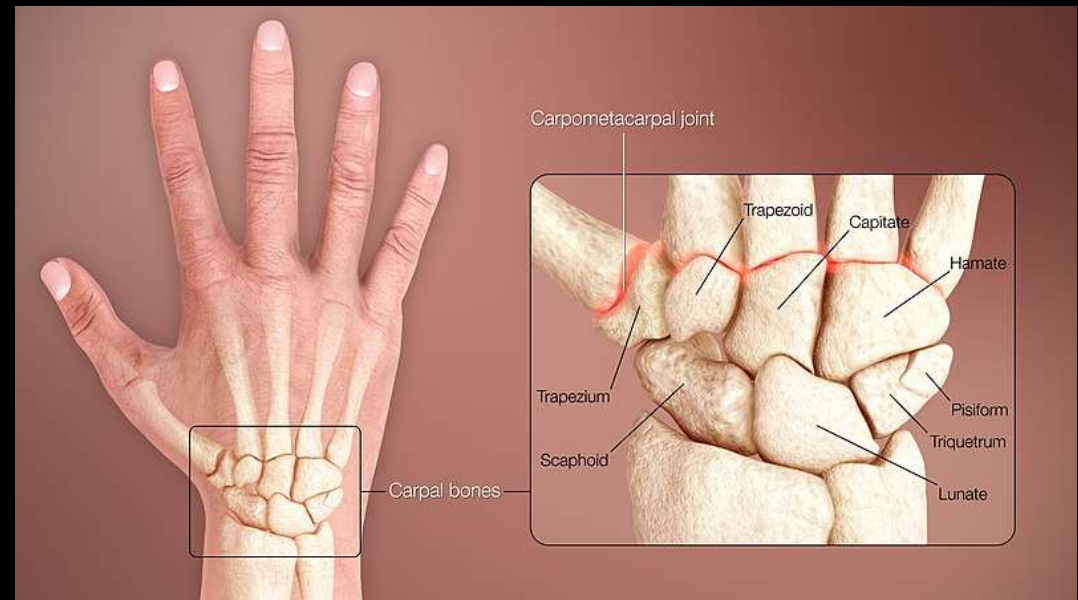

Intercarpal Joints :



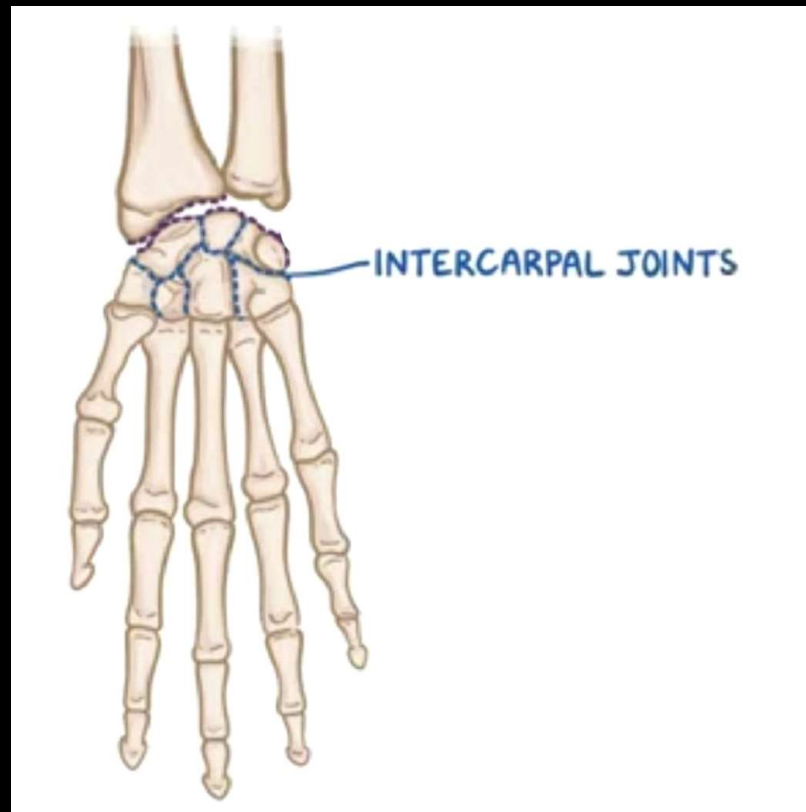

Intercarpal Joints :



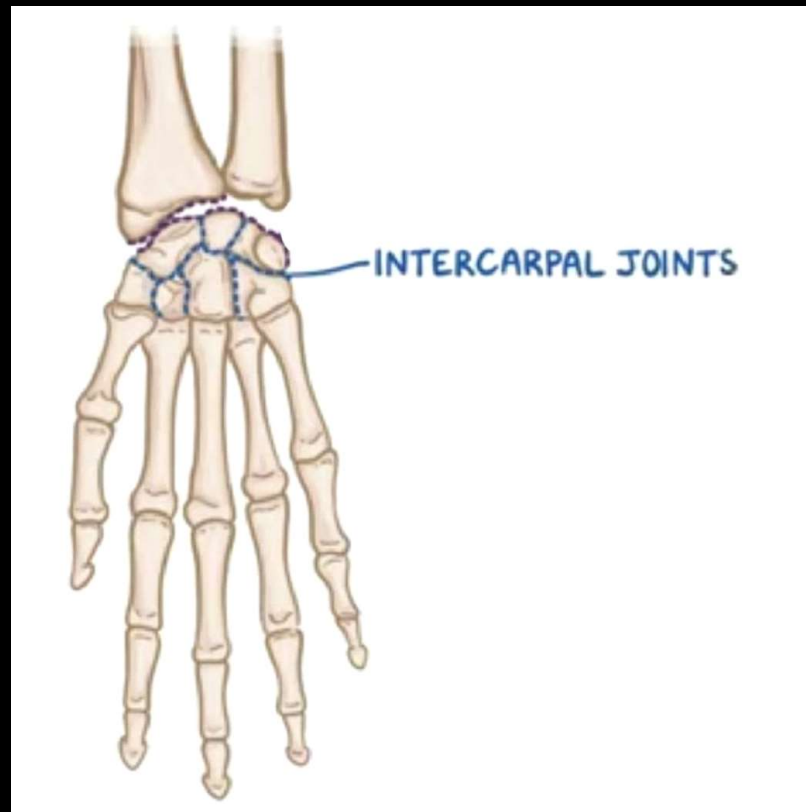

Carpometacarpal and Intermetacarpal Joints :



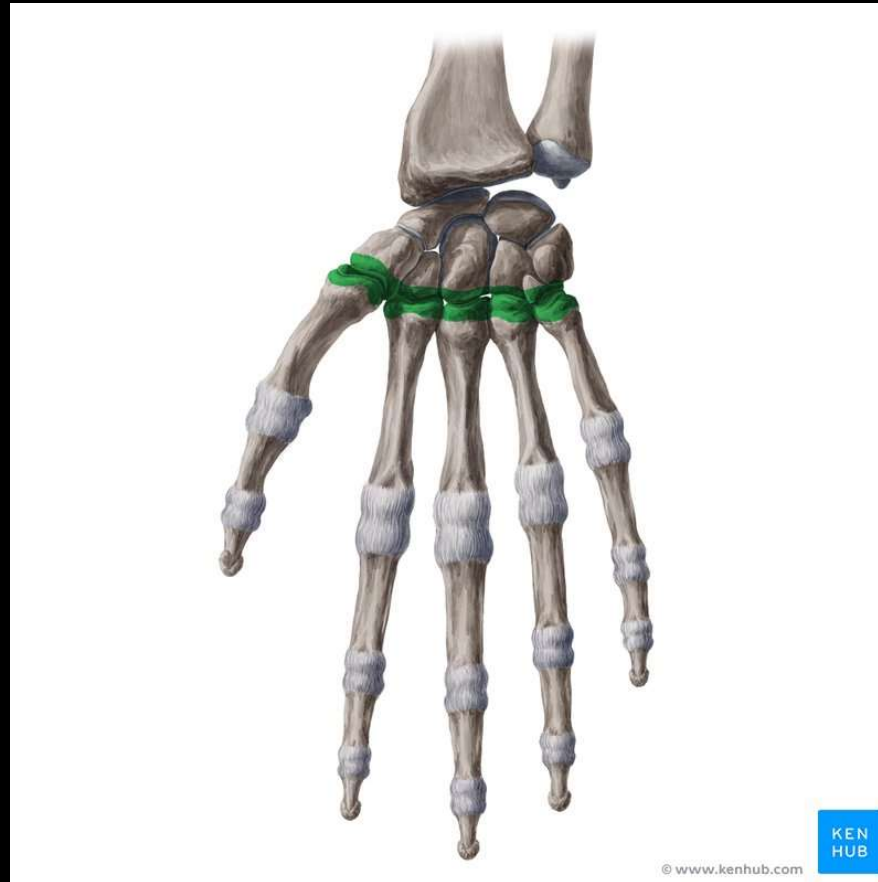

Metacarpophalangeal Joints Interphalangeal Joints :

