anatomy of the digestive system

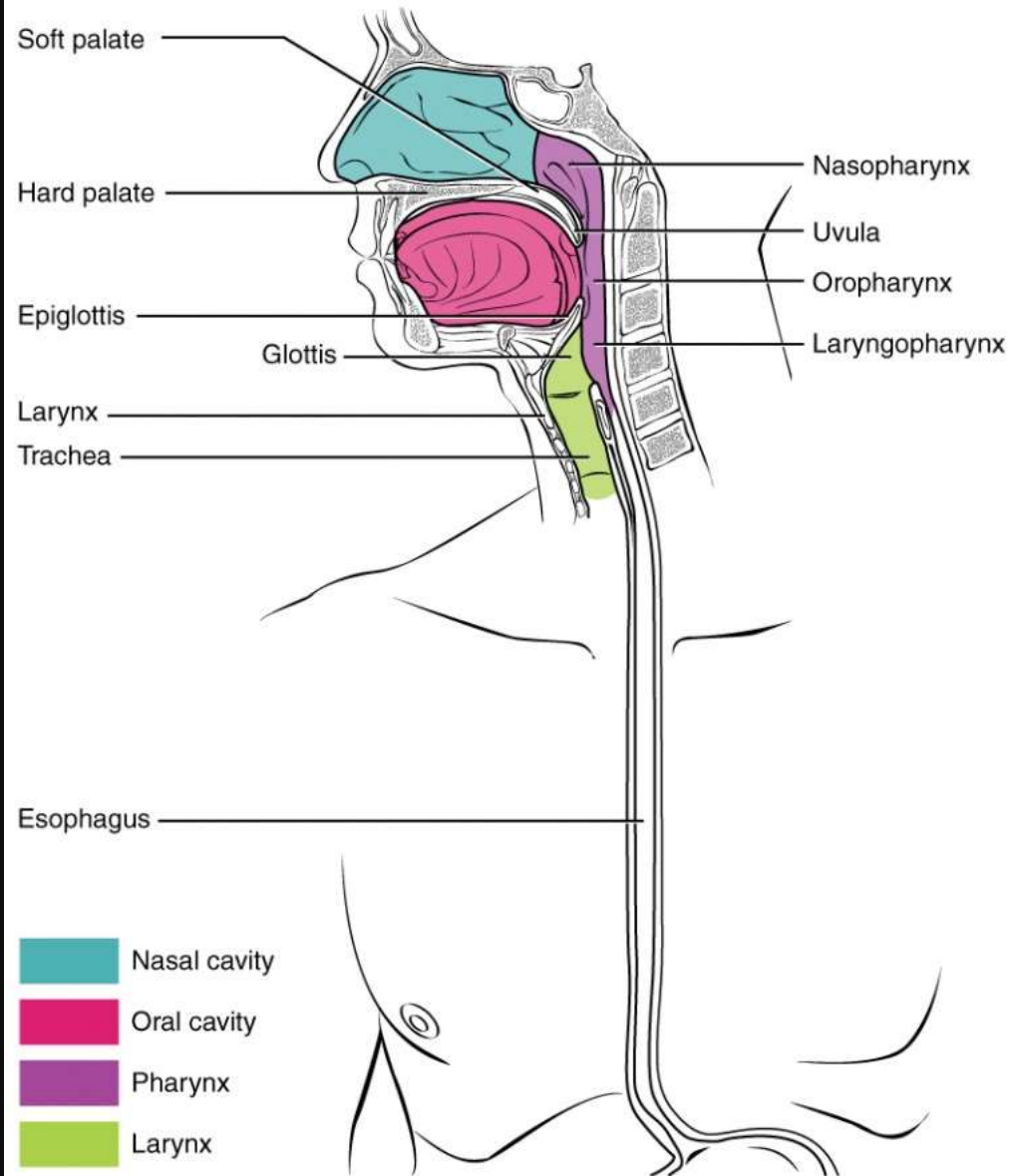

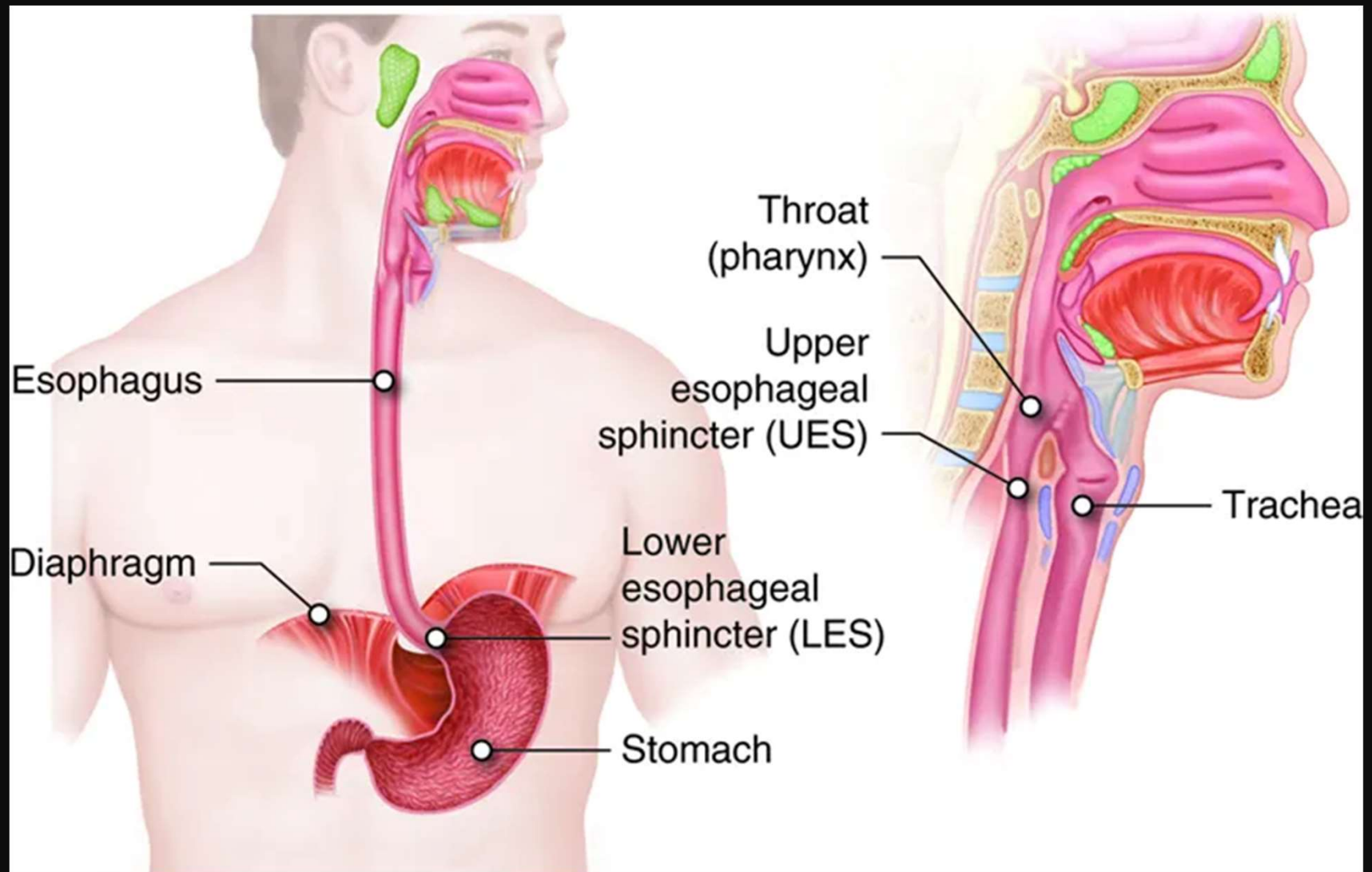

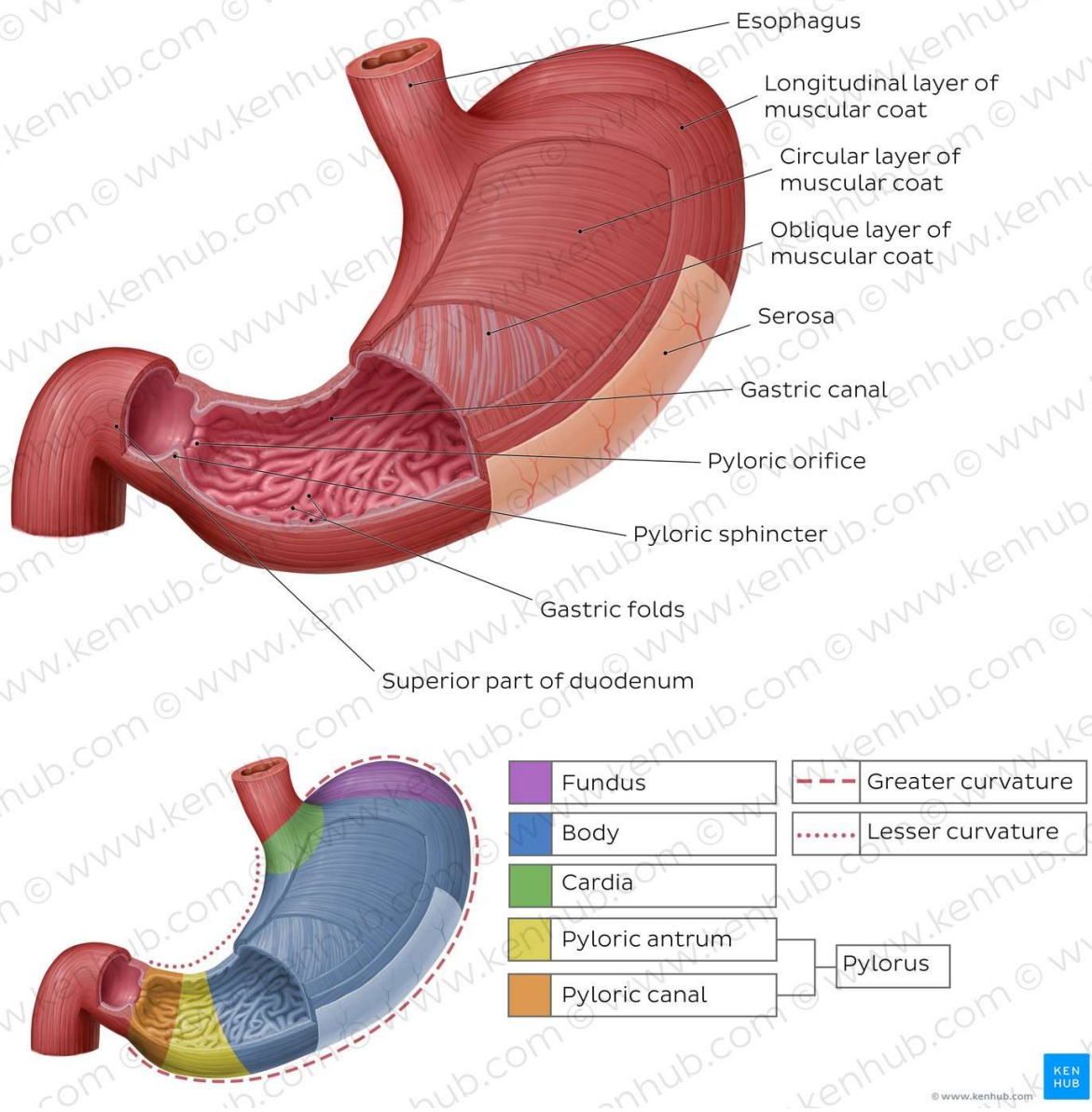

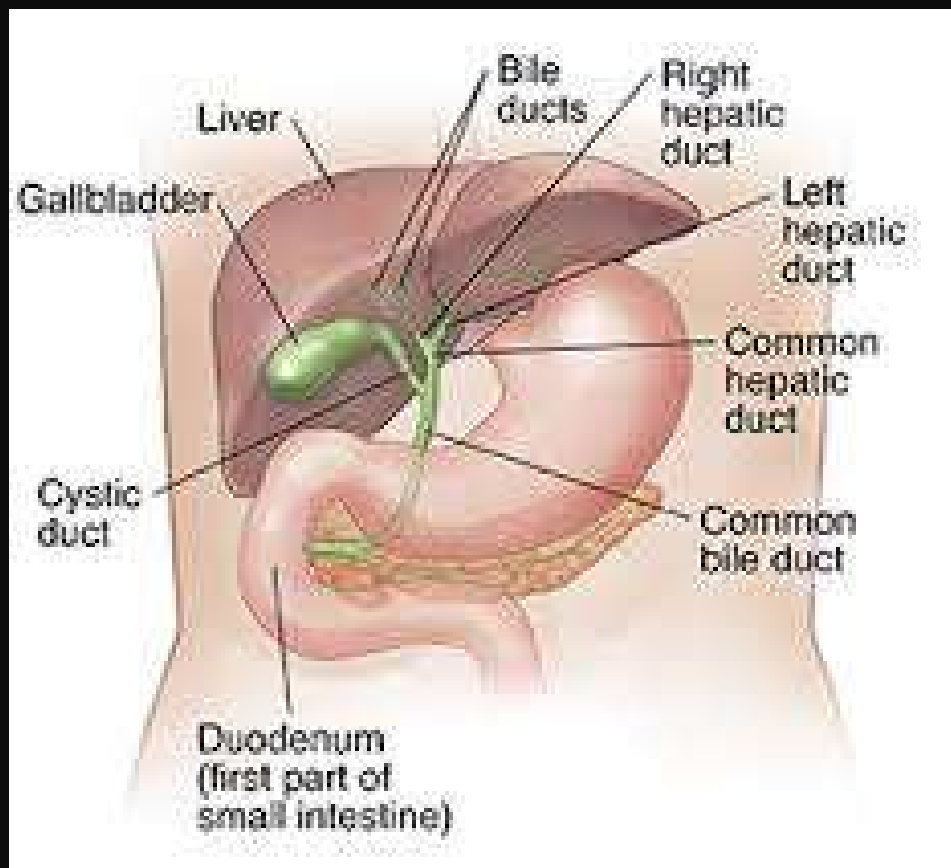

Normal Anatomy of Biliary Tree



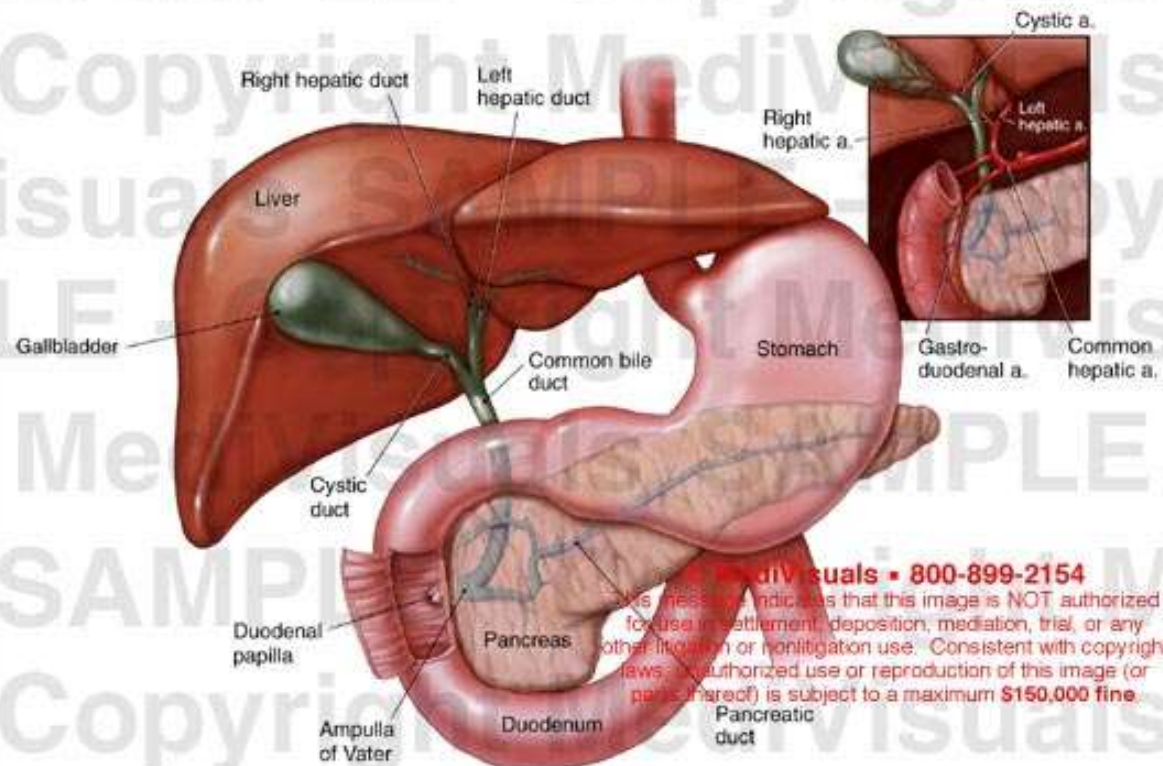

Exhibit# 02224-01X



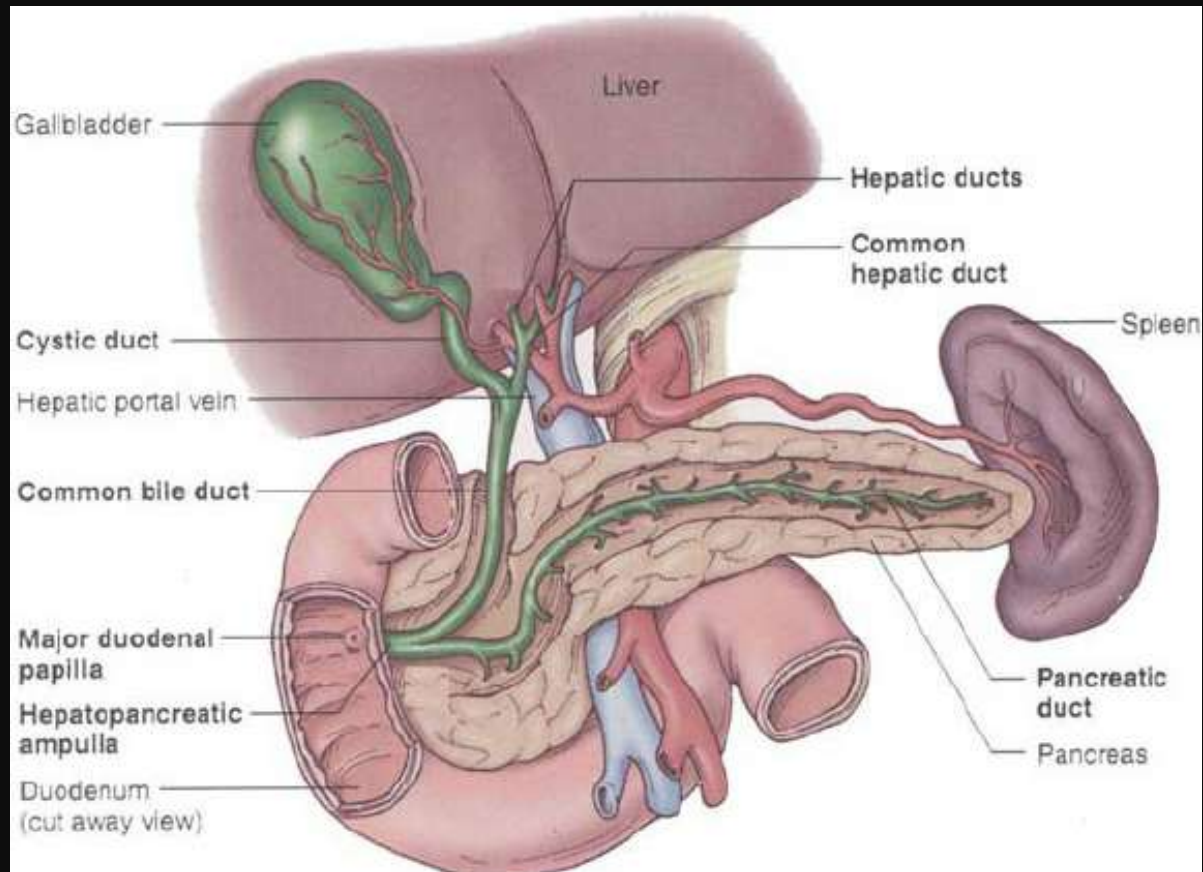

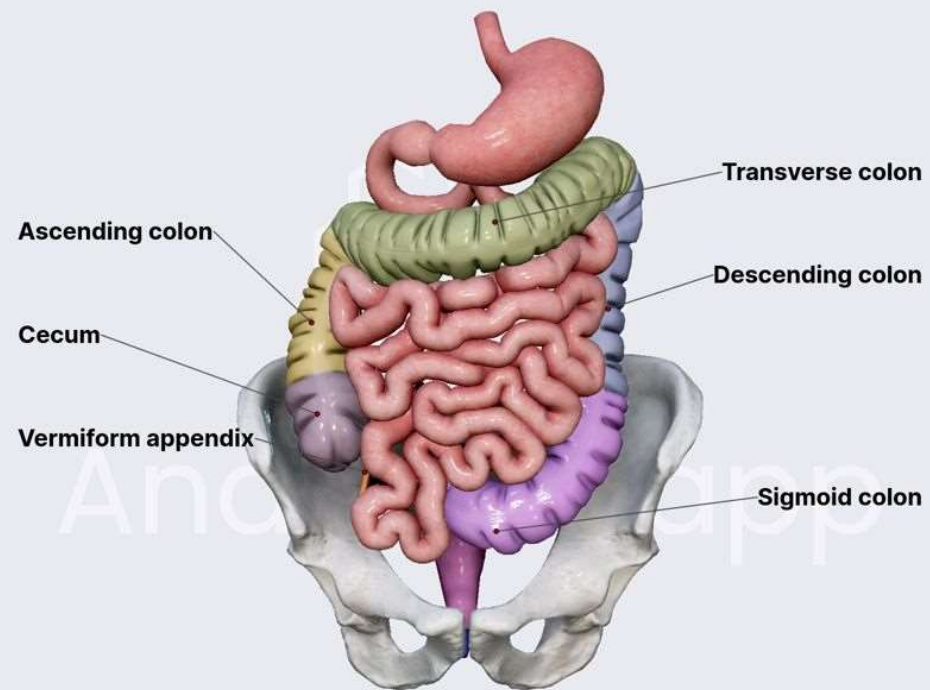

Figure 2.1





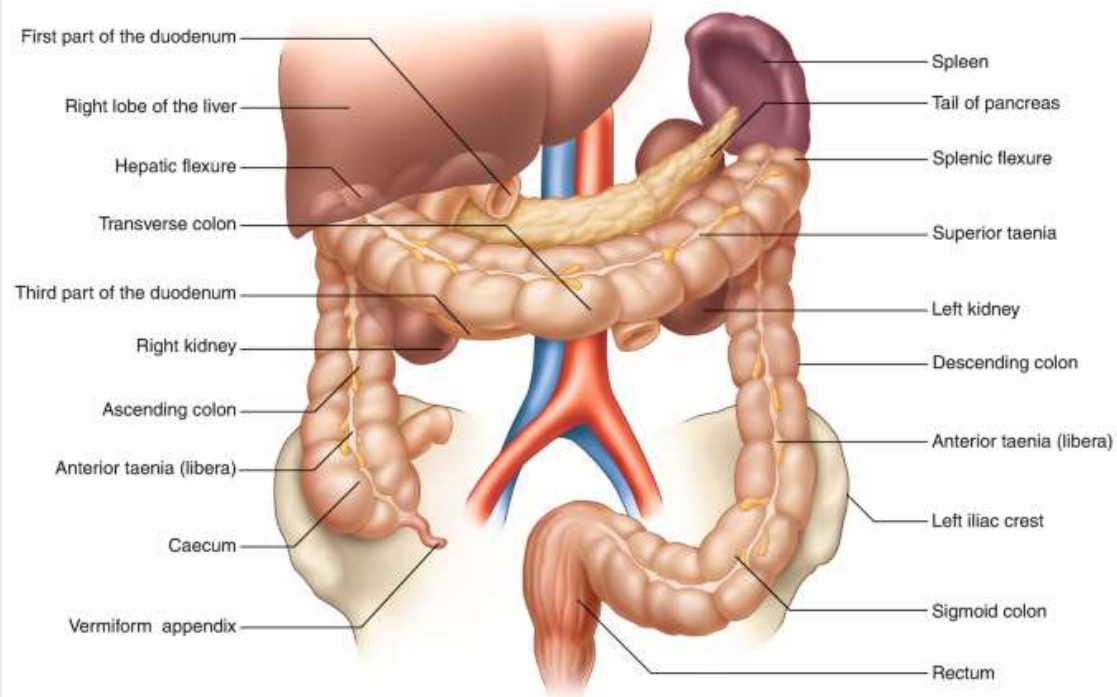

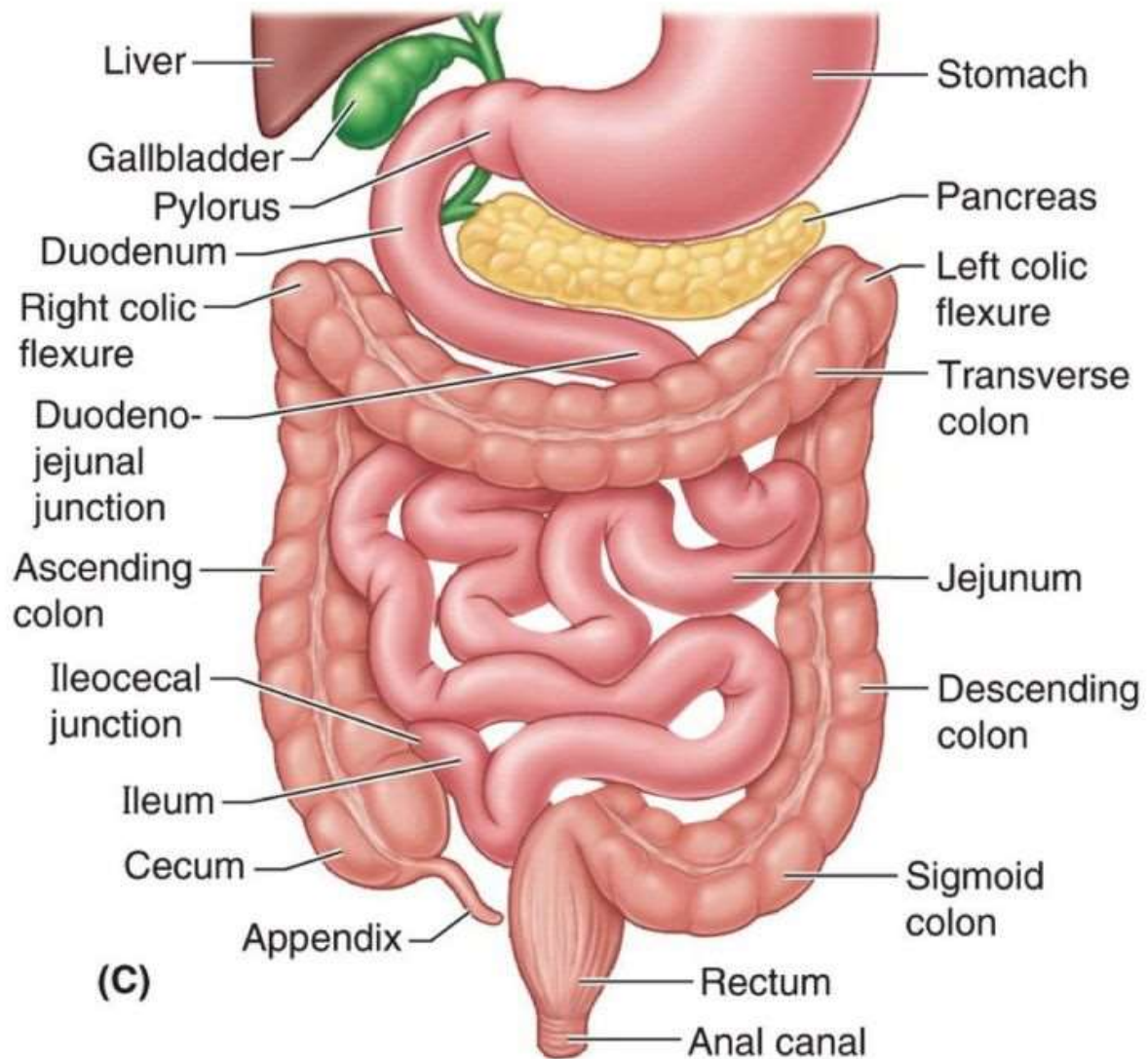

Anterior v